



Carle Illinois Microsurgery and Endoscopic Hands-On Course

Collaboration Space

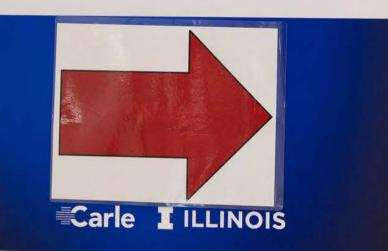







University of Illinois

Medical Sciences Building

Carle Illinois College of Medicine

506 S Mathews Ave, Urbana

















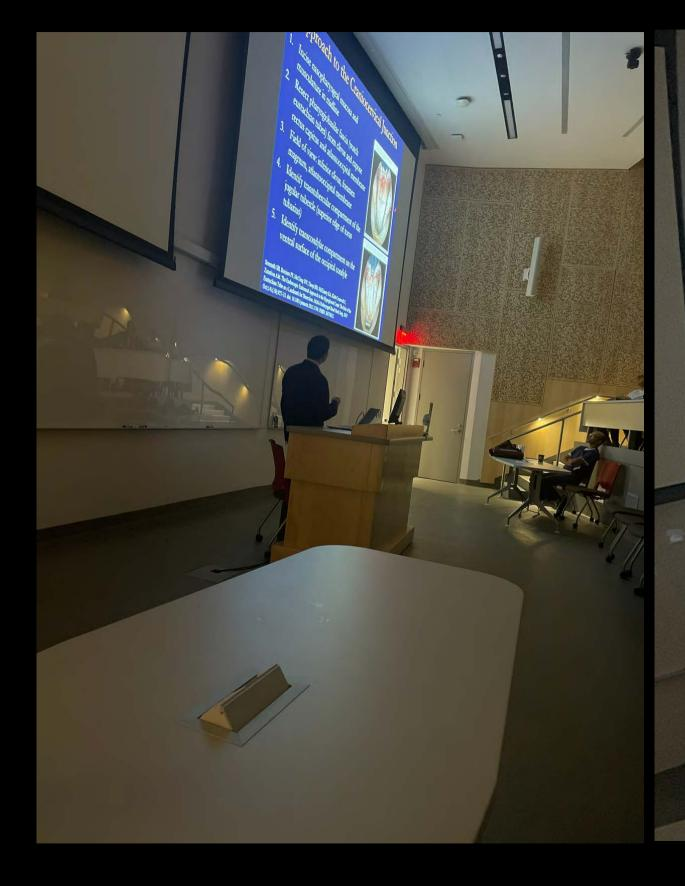

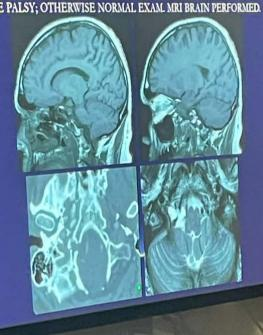

62 YEAR OLD MAN PRESENTING WITH A RIGHT HYPOGLOSSAL NERVE PALSY. UNDERWENT TONGUE BIOPSY AT AN OUTSIDE HOSPITAL (NORMAL). EXAM REVEALS A COMPLETE RIGHT 12TM NERVE PALSY; OTHERWISE NORMAL EXAM. MRI BRAIN PERFORMED.

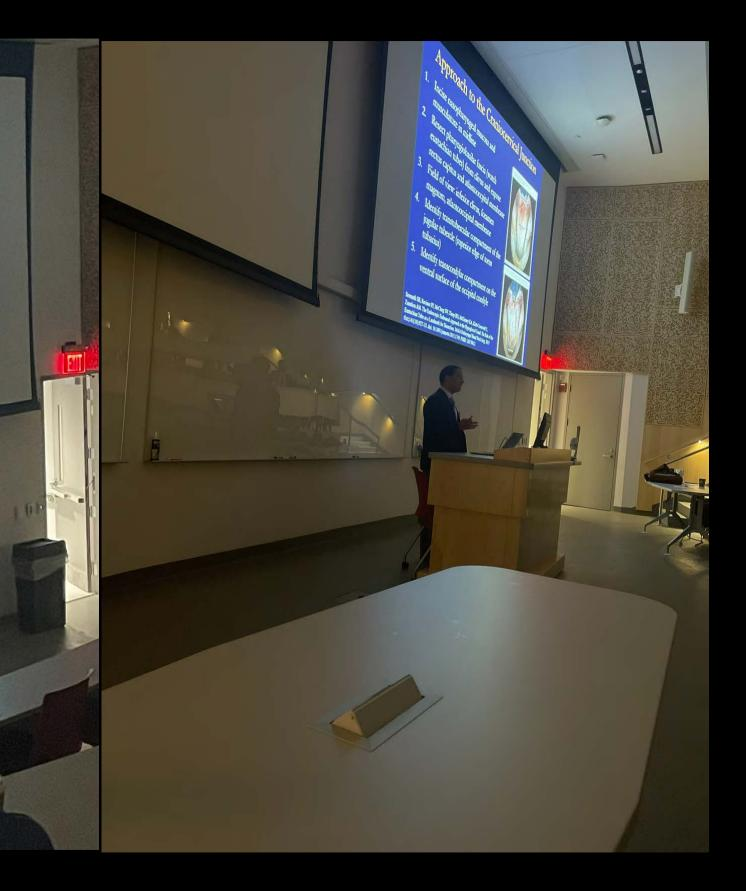

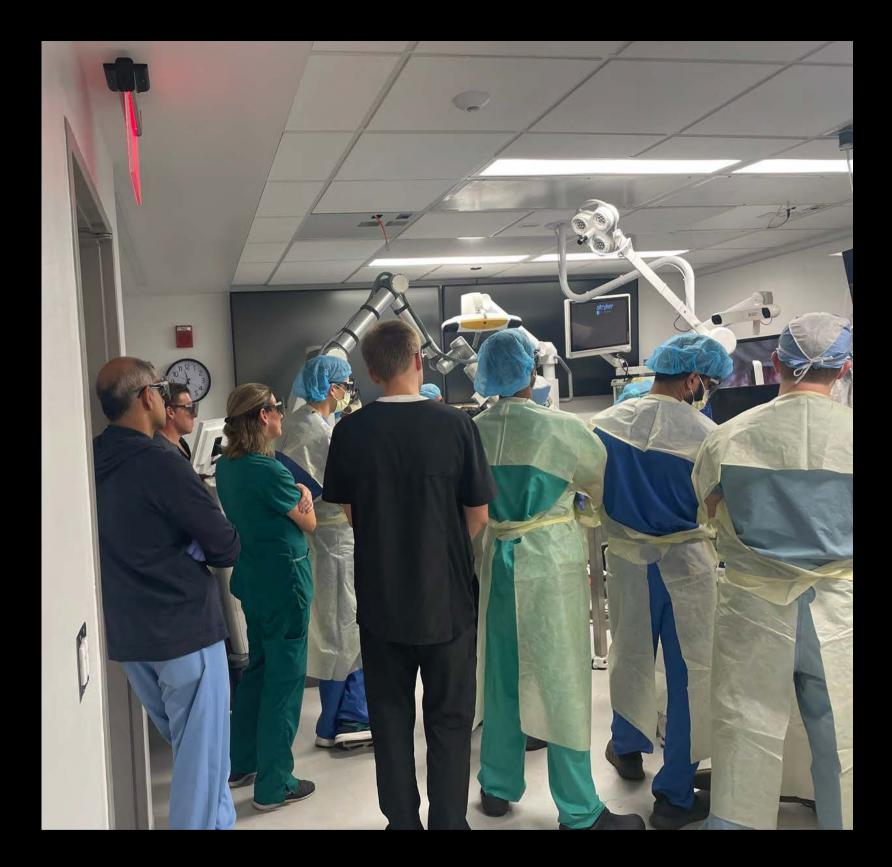

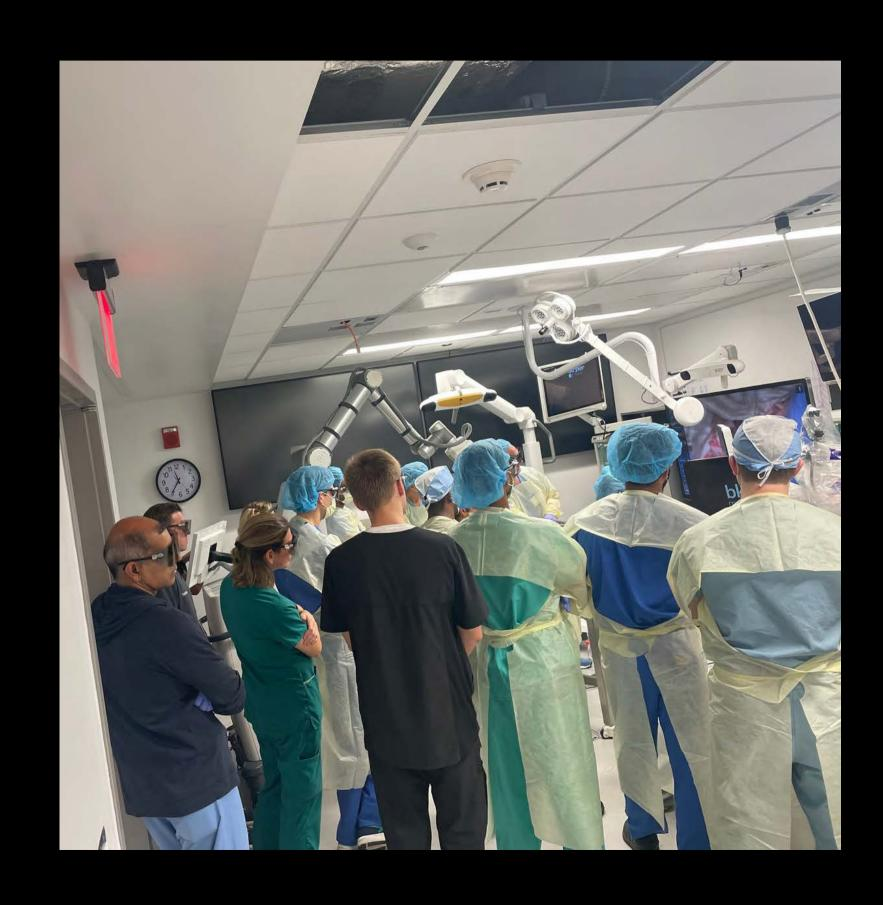

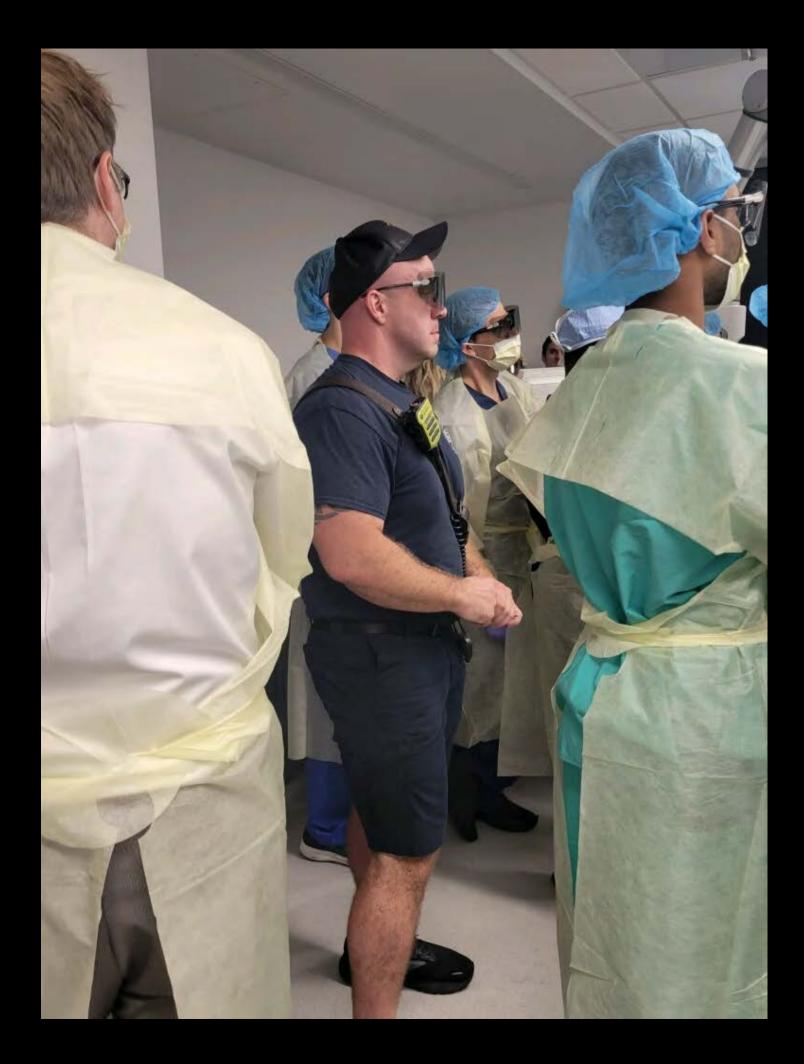



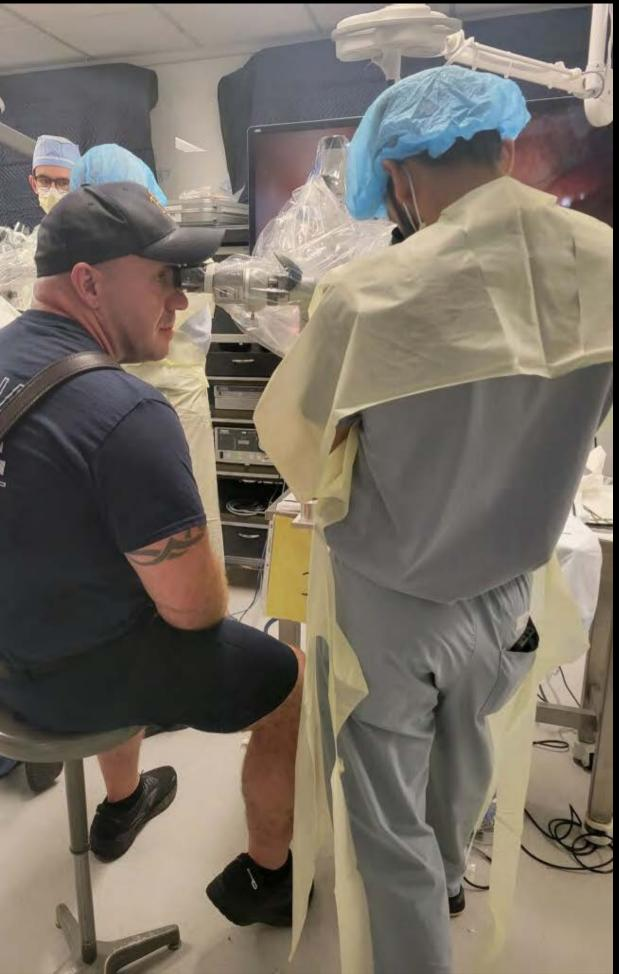

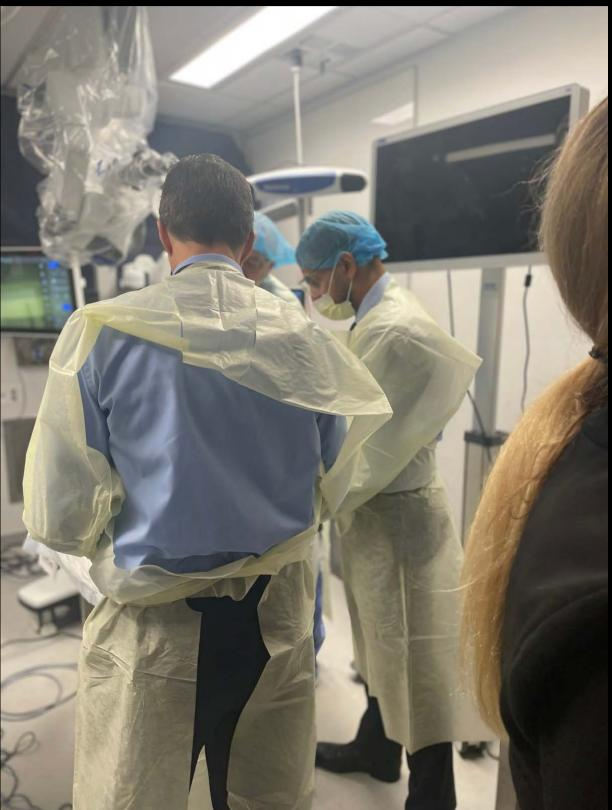

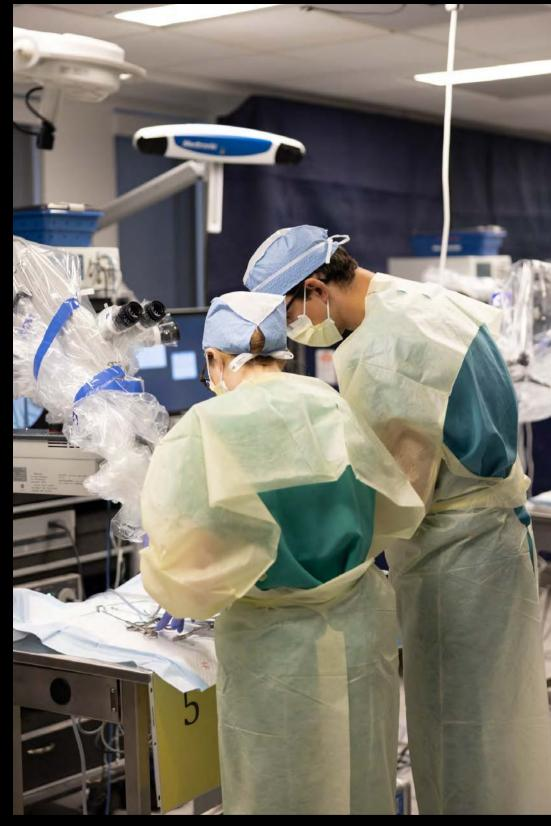



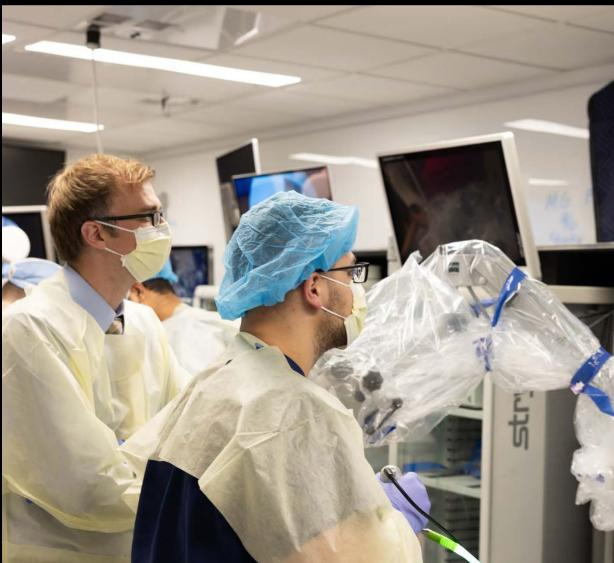

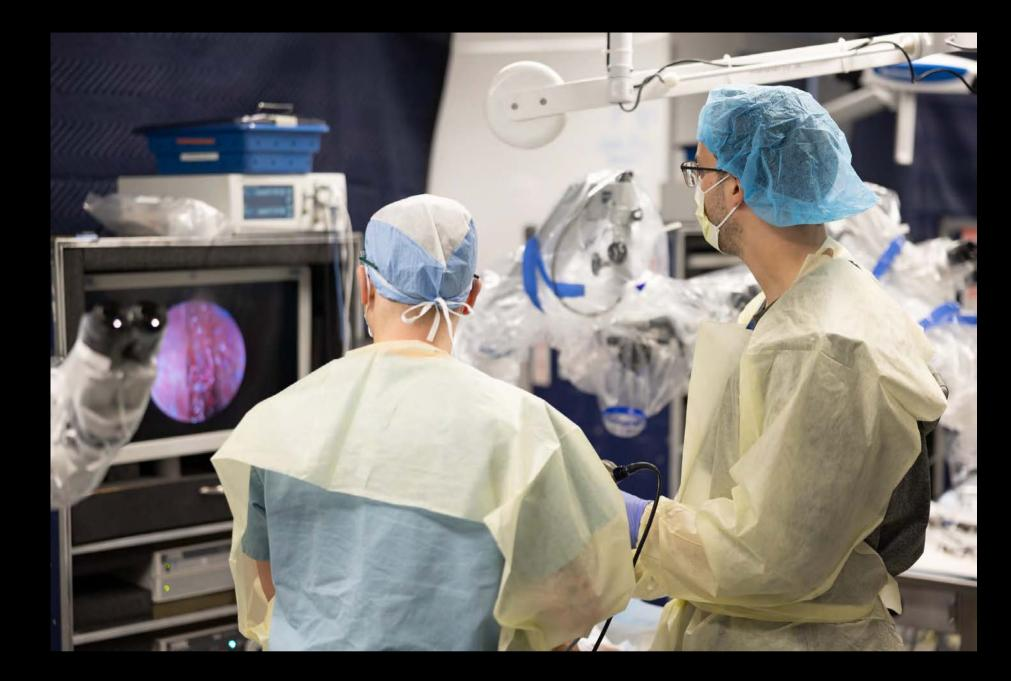

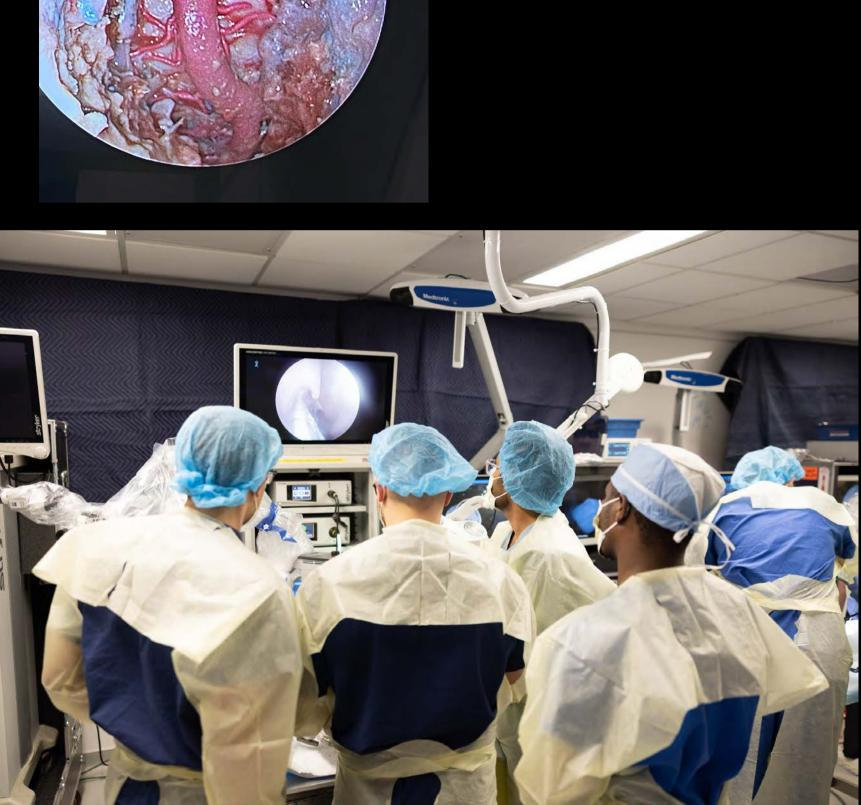

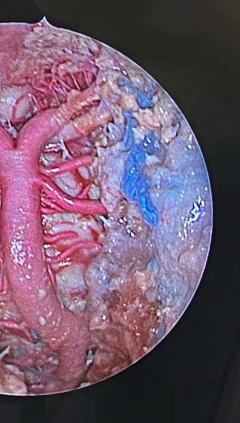

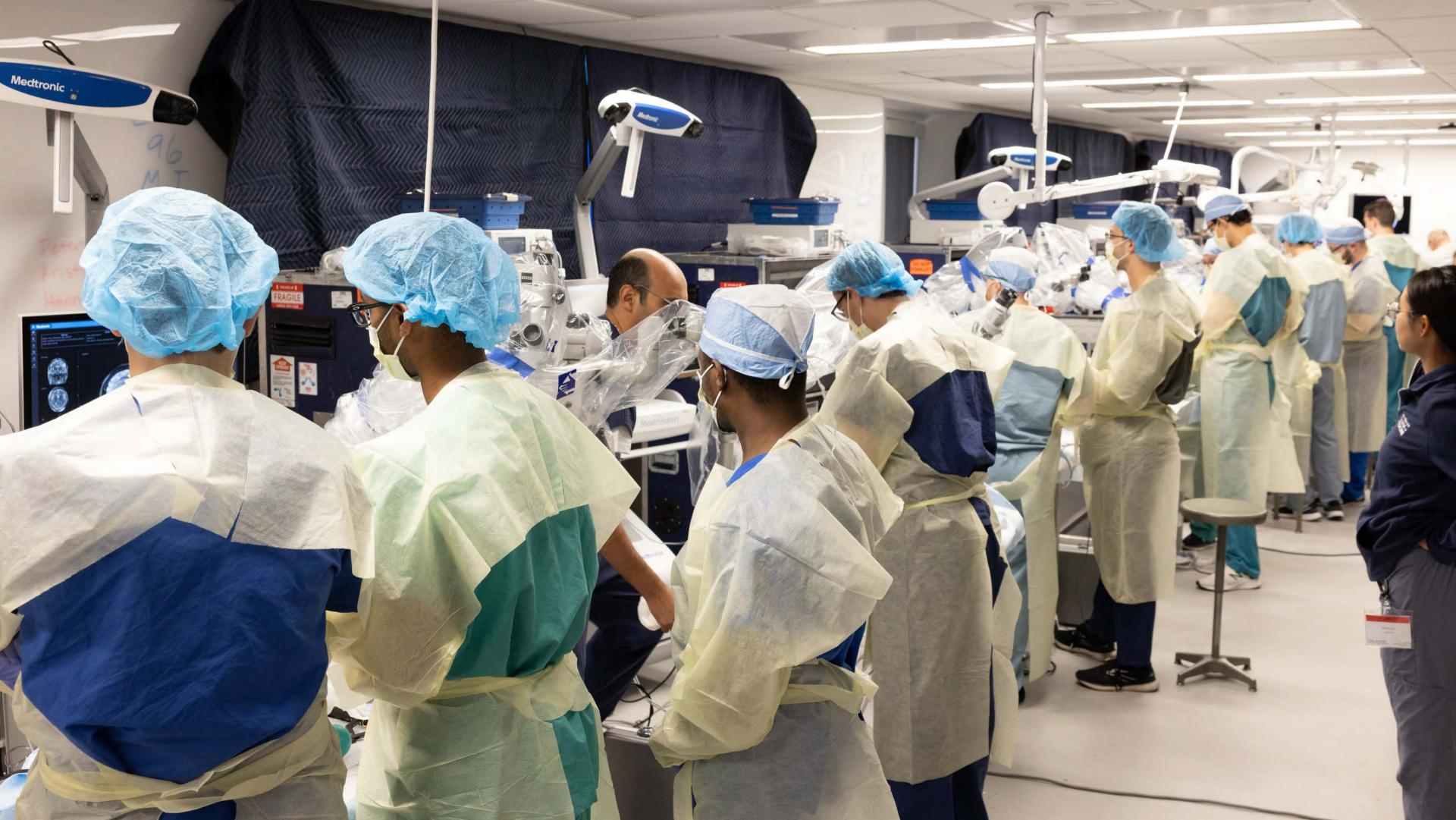

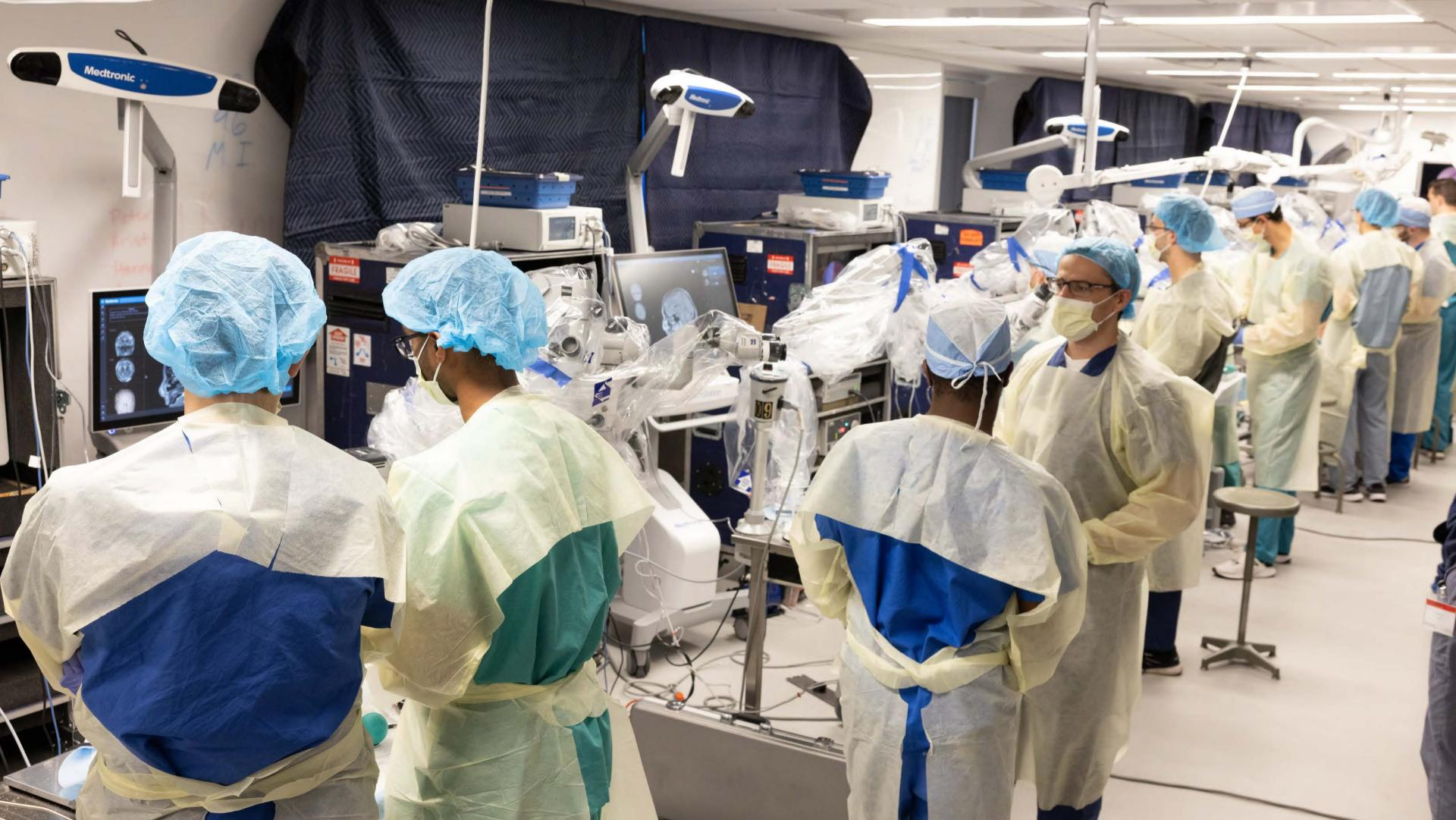

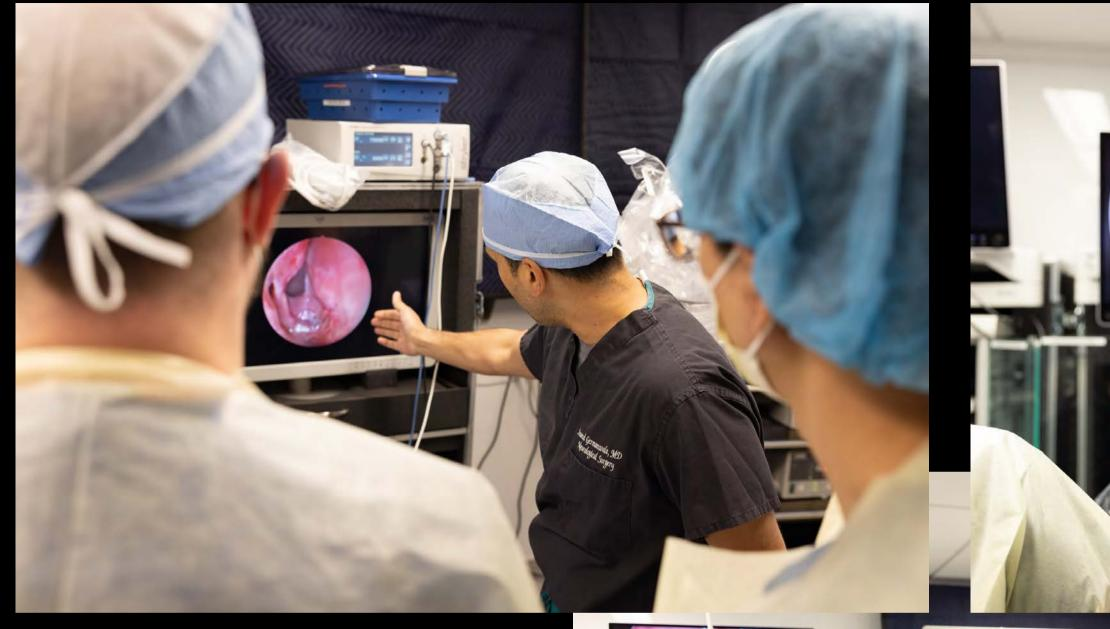

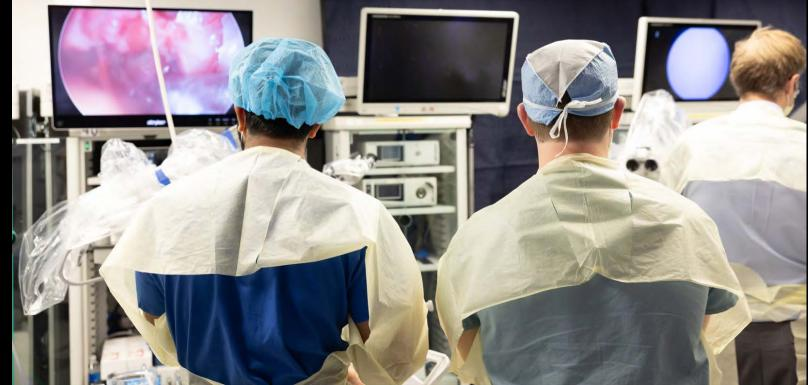

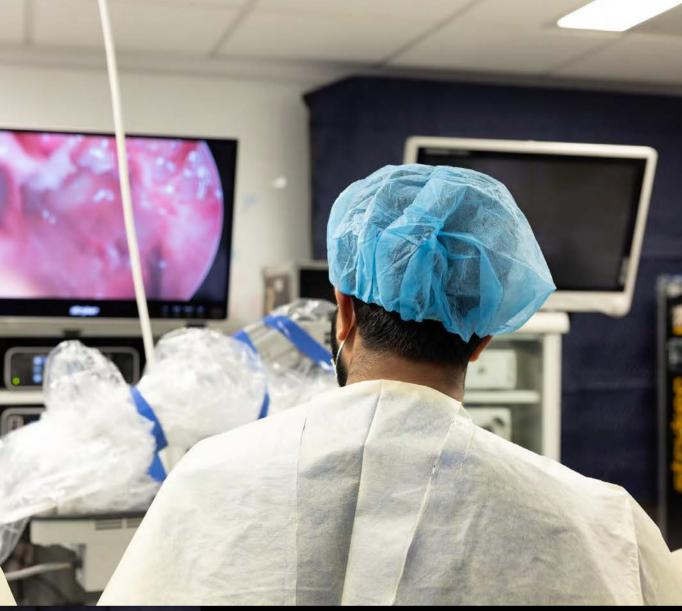

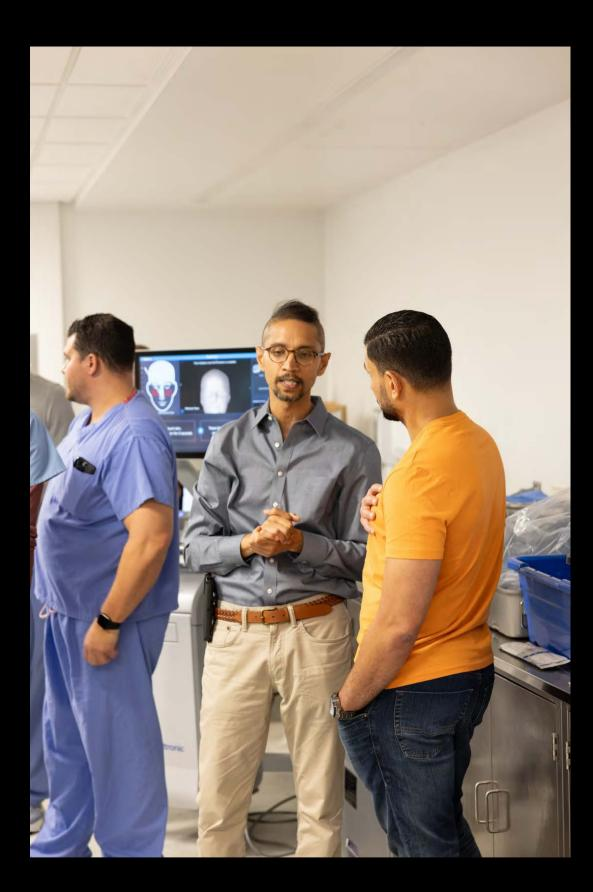

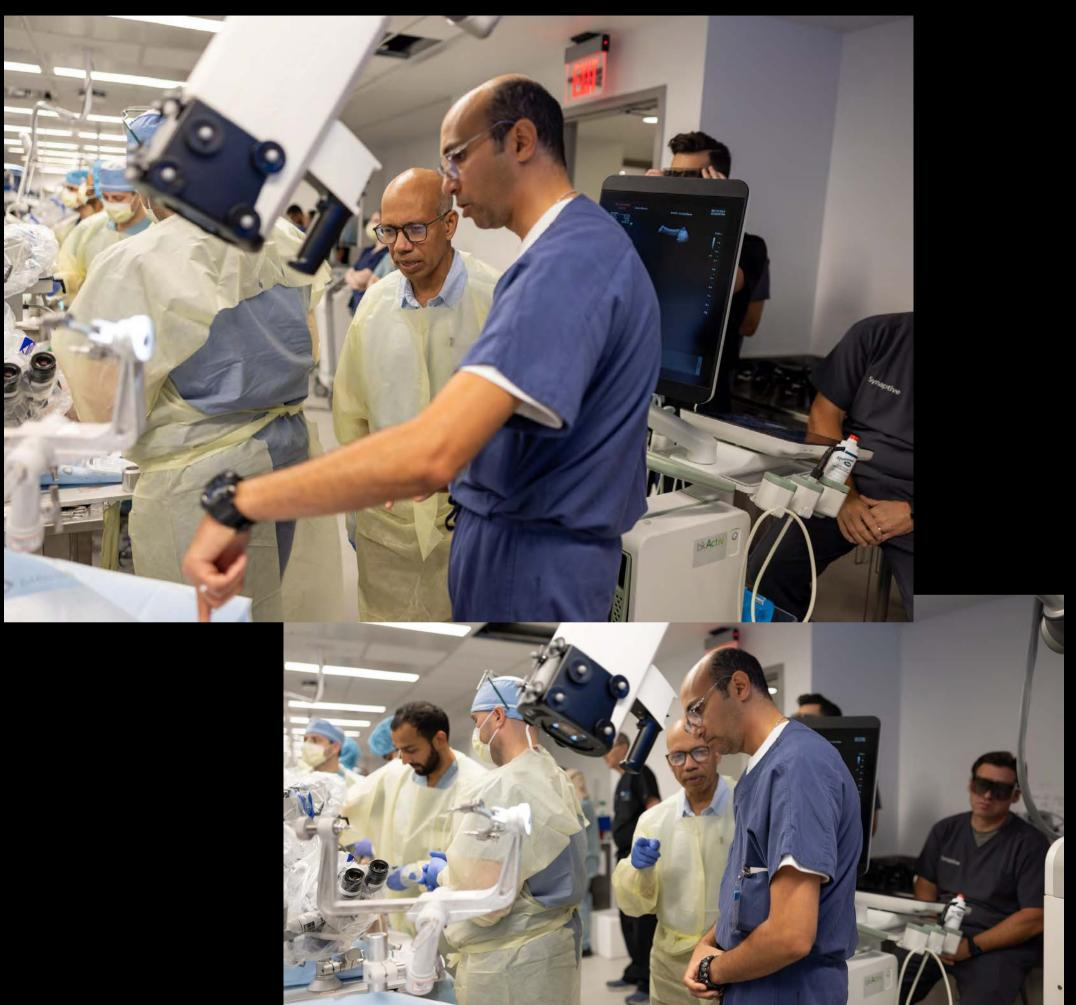



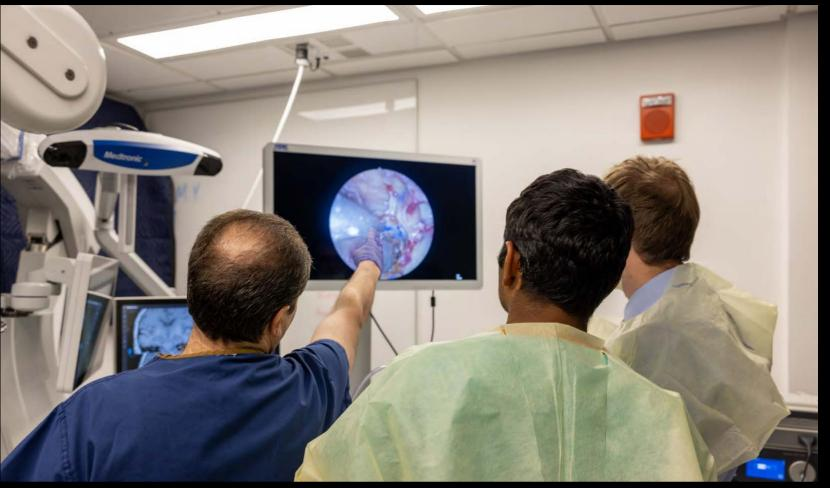

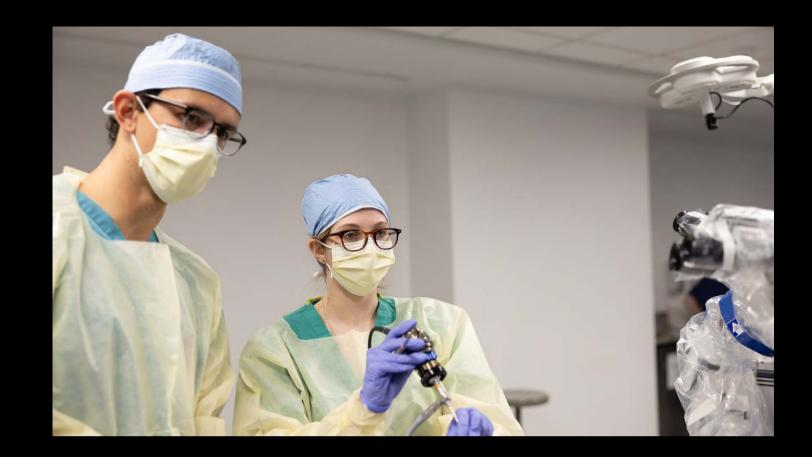

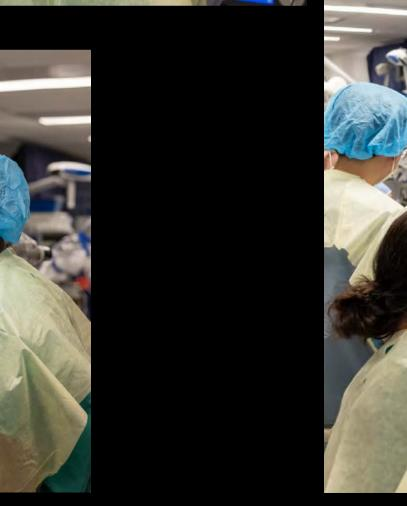



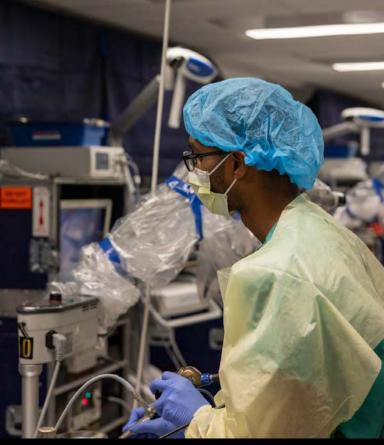

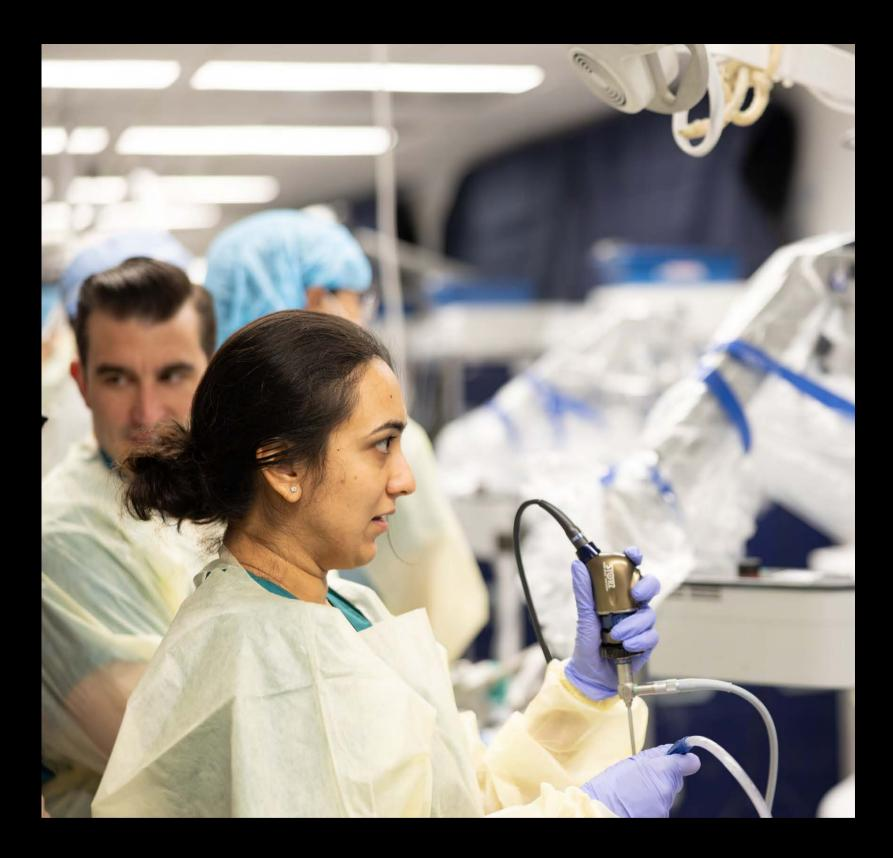

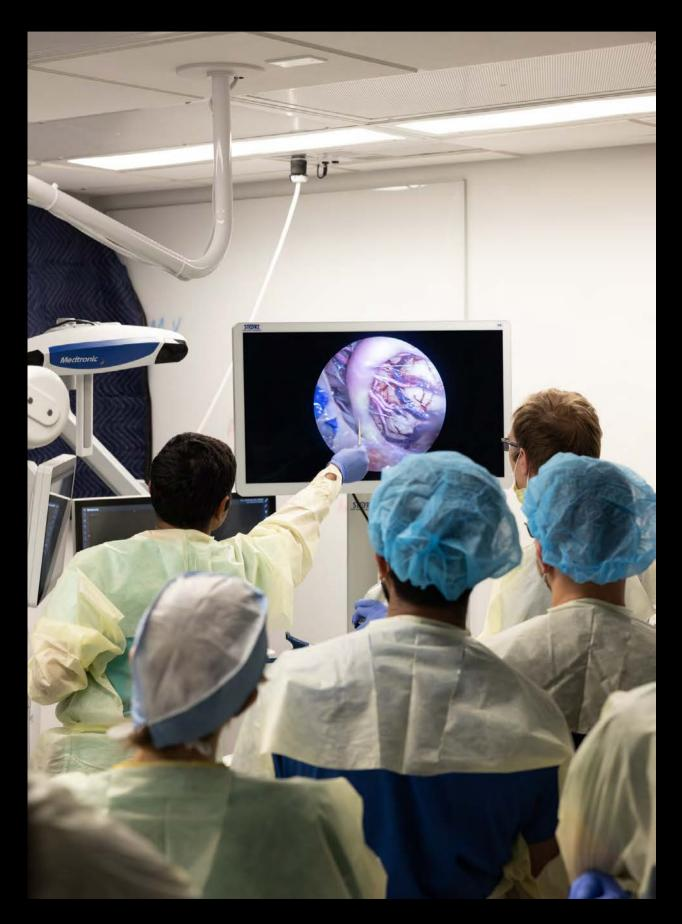

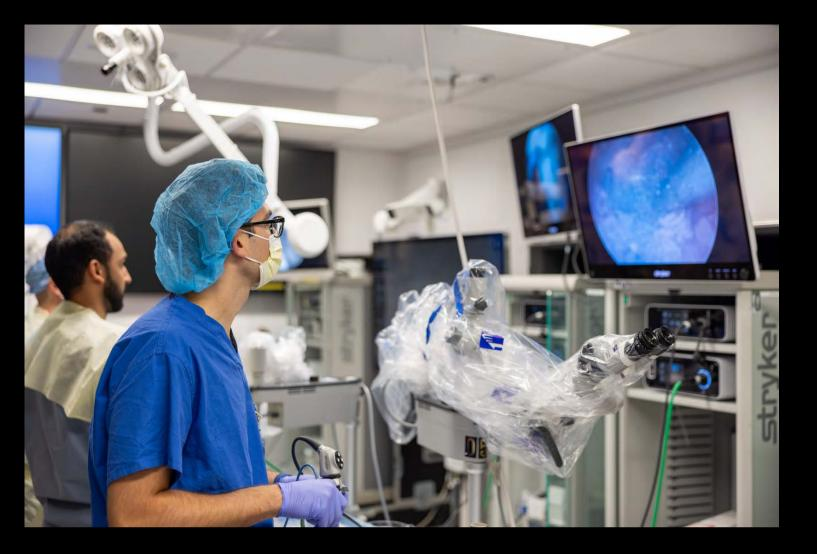

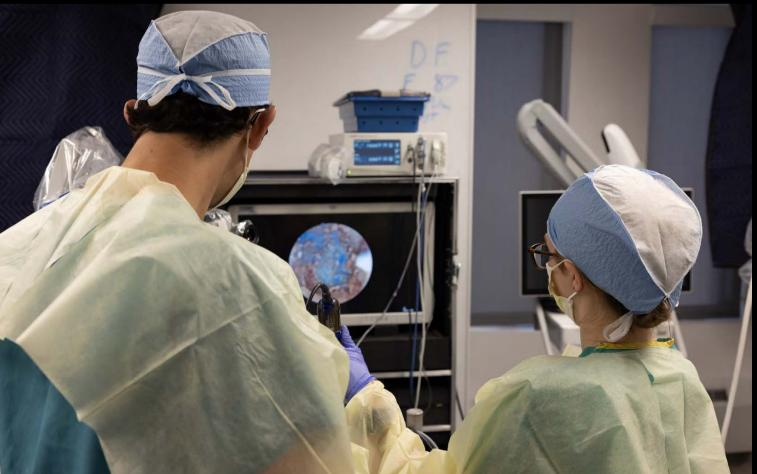

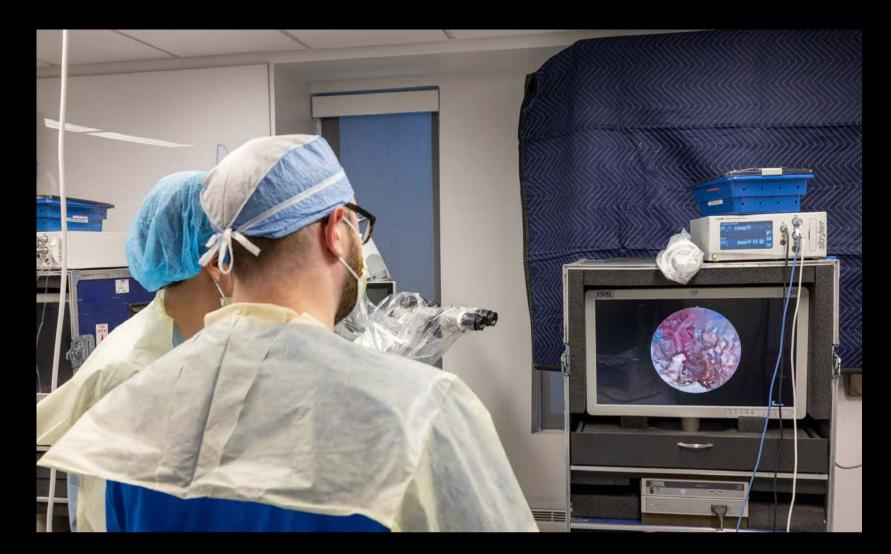

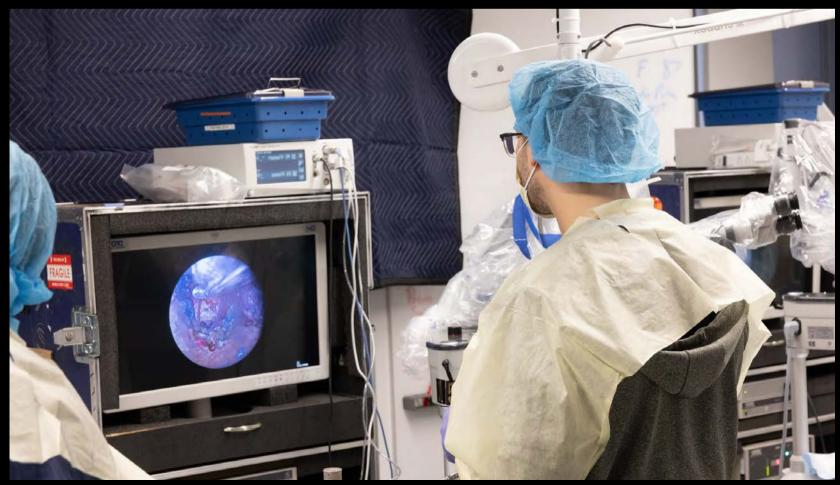

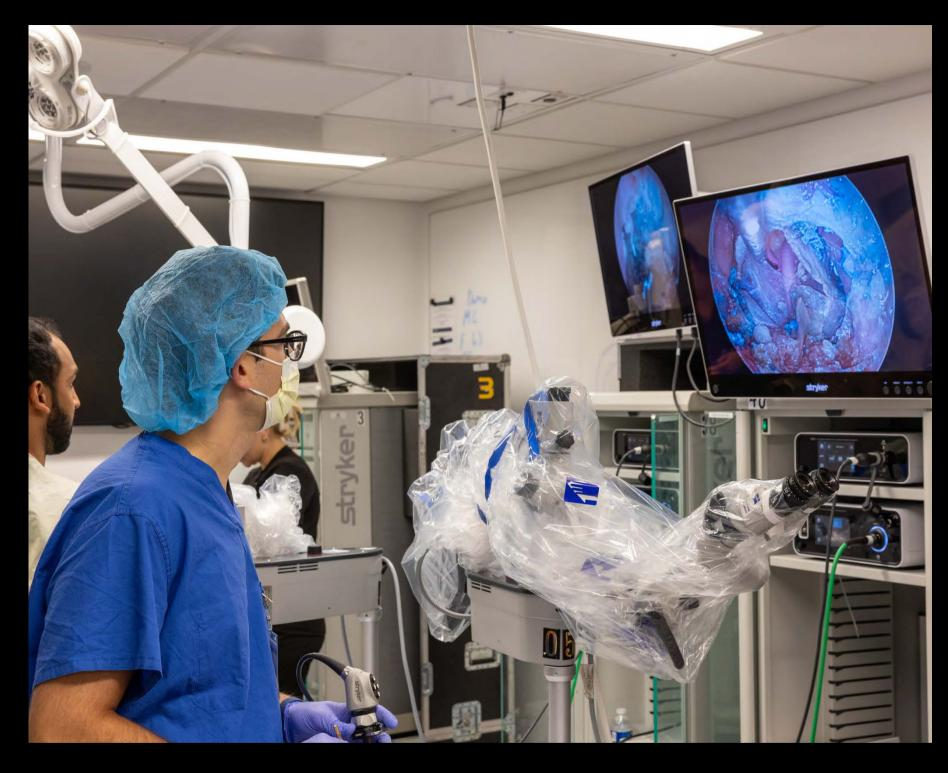

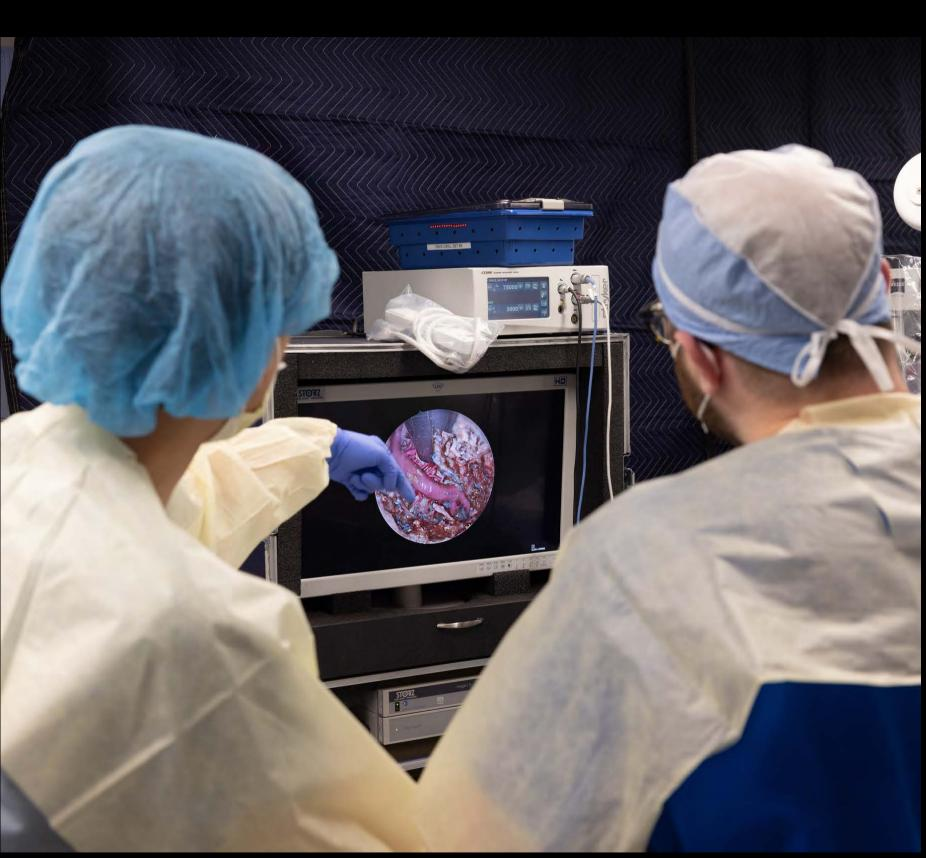





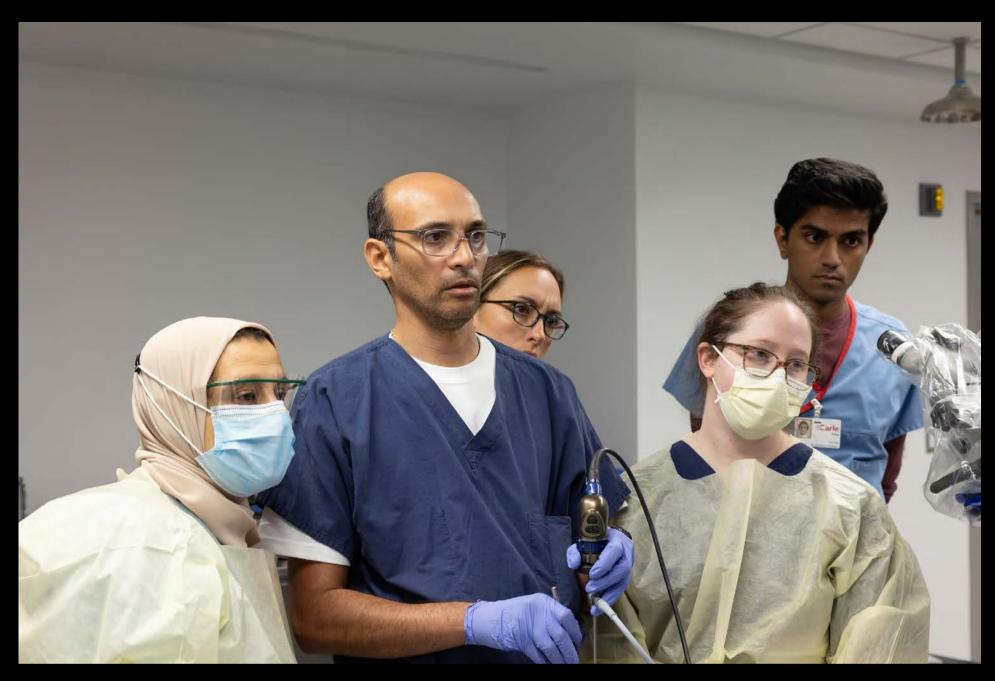

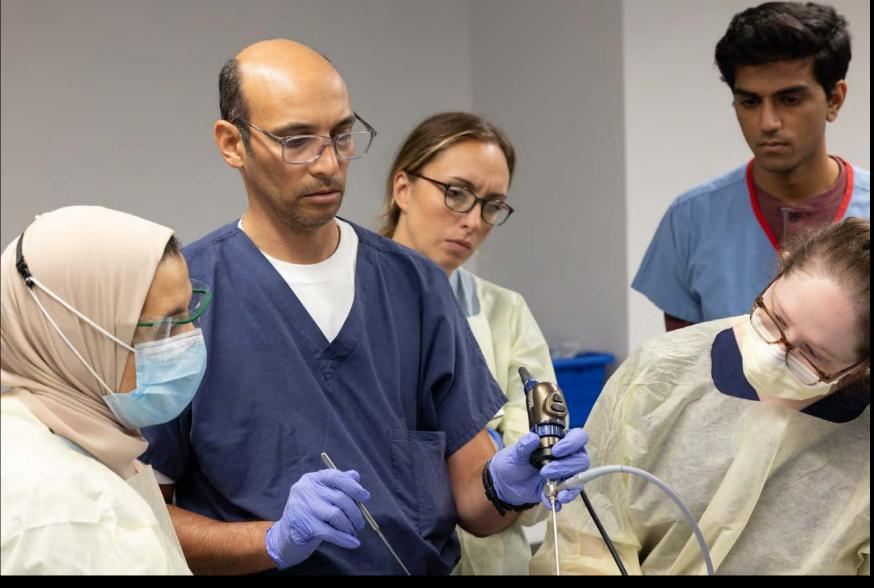

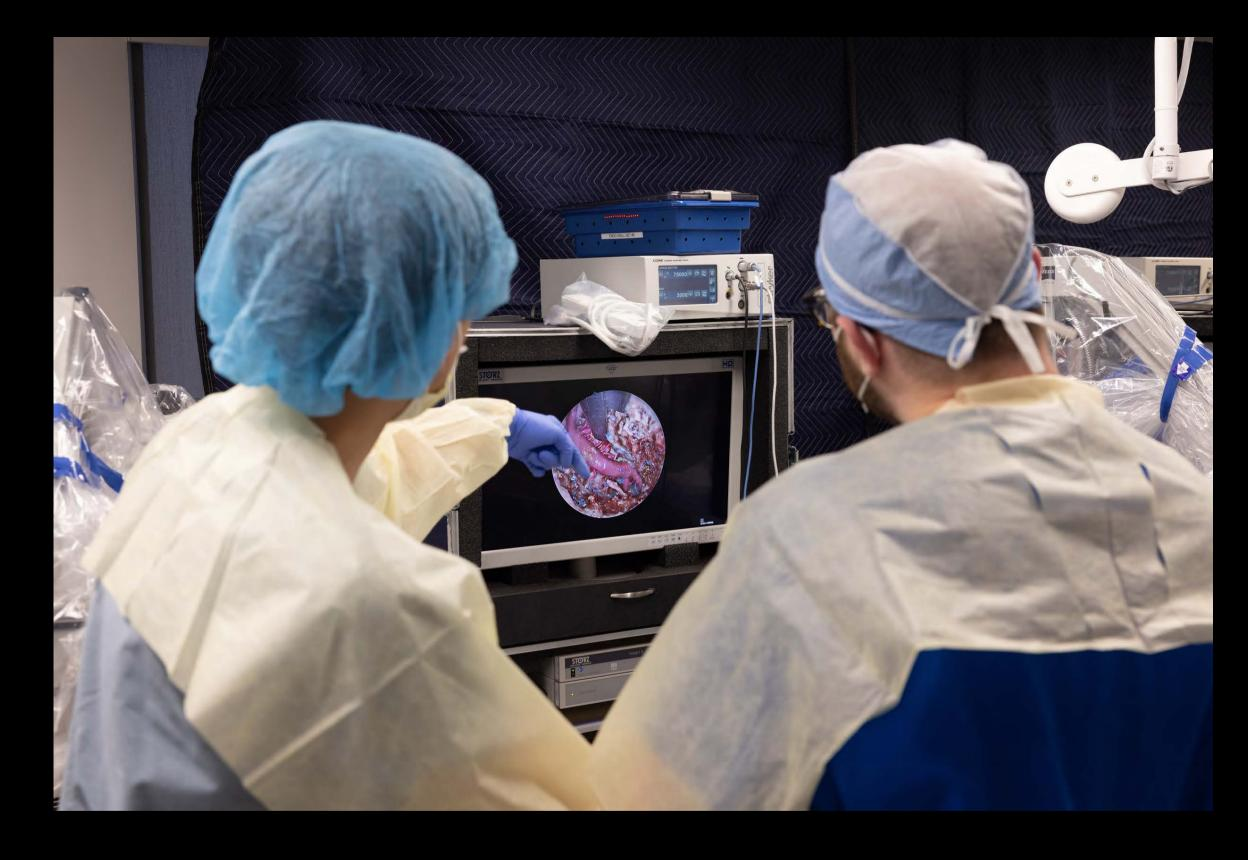

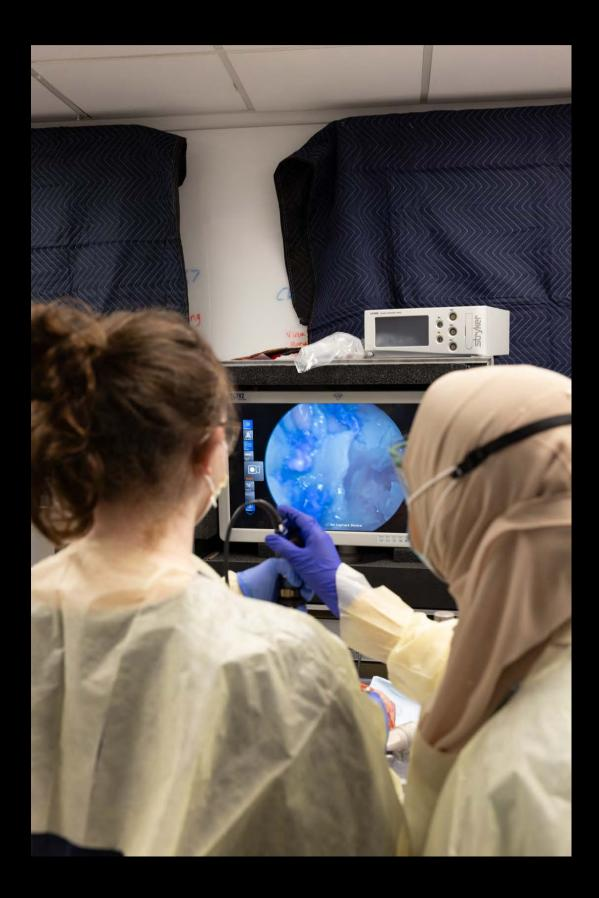

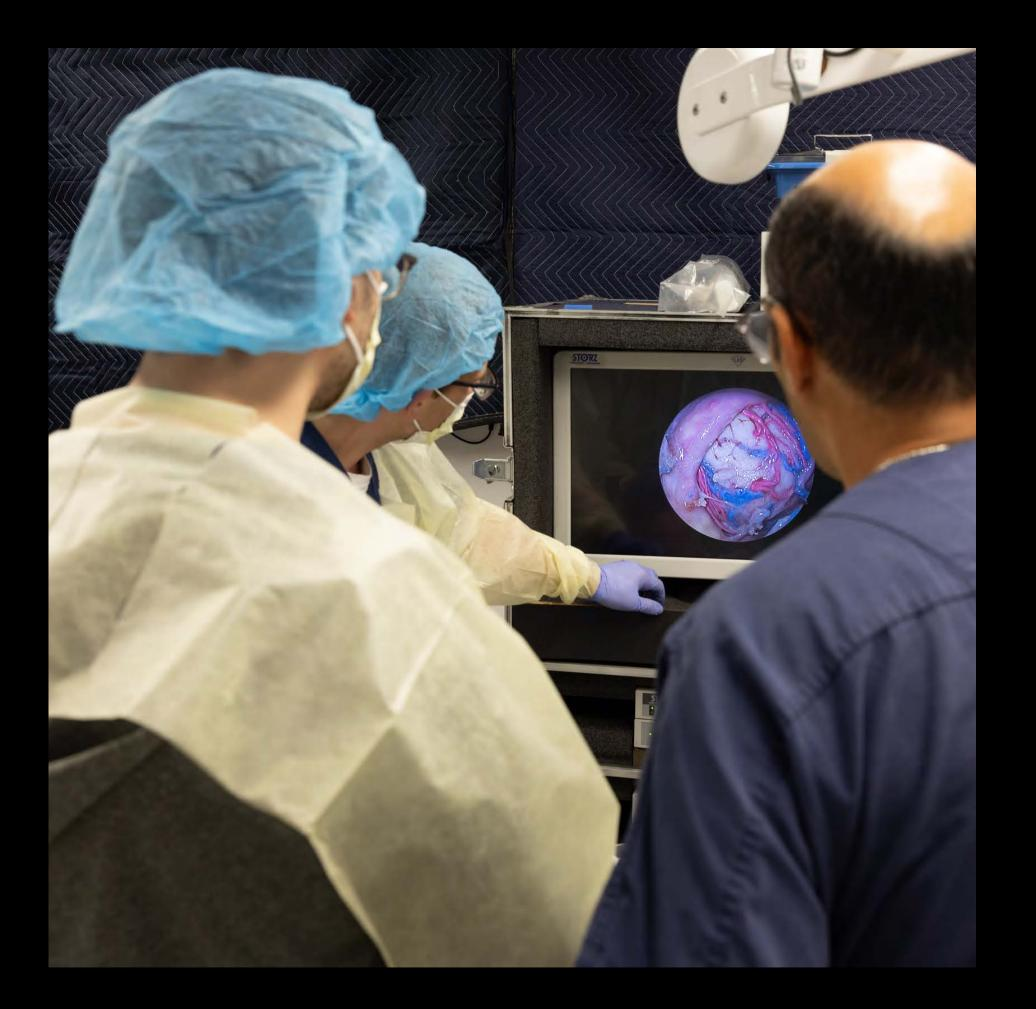

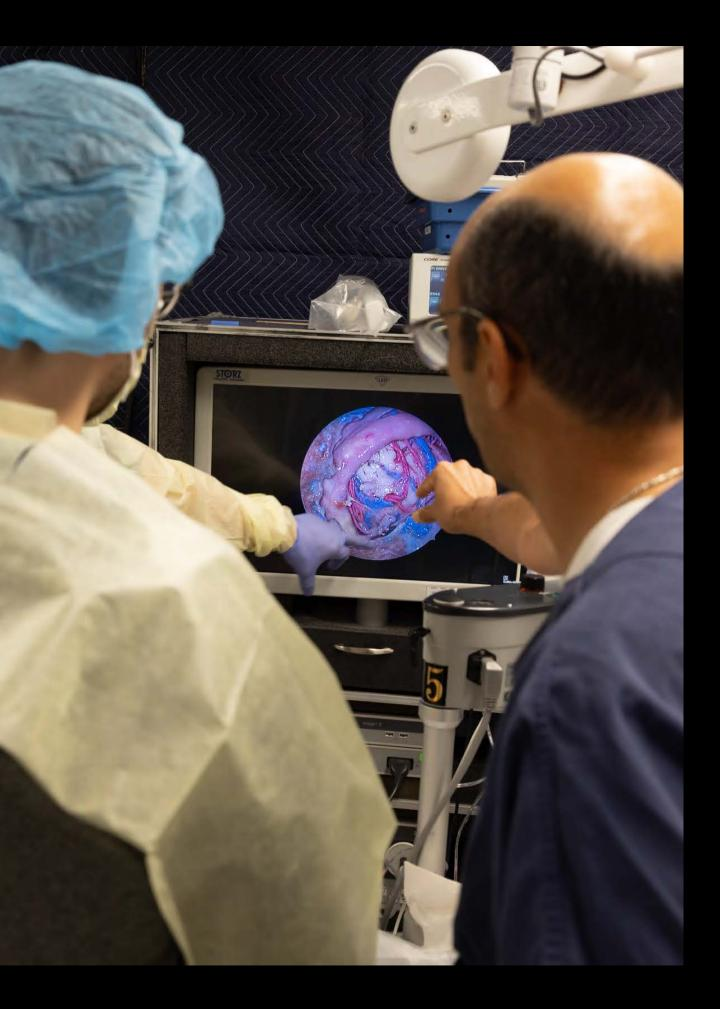

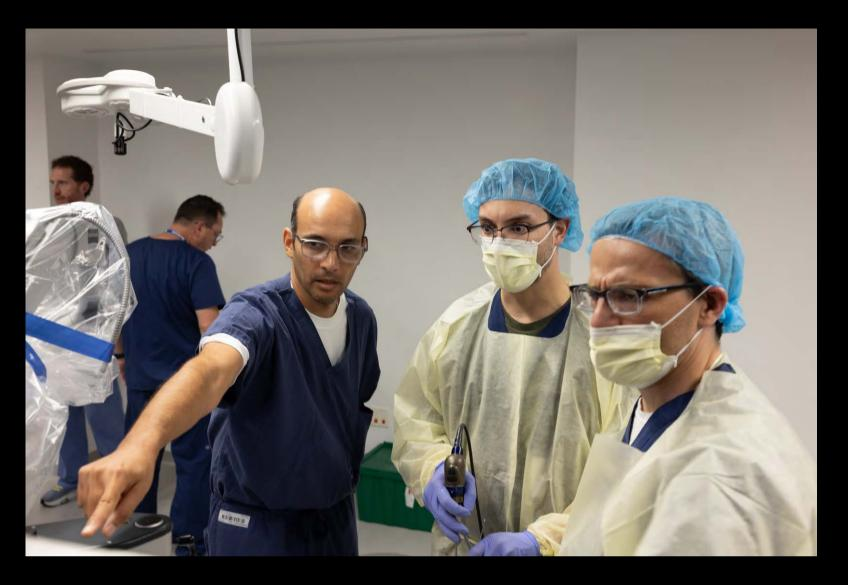

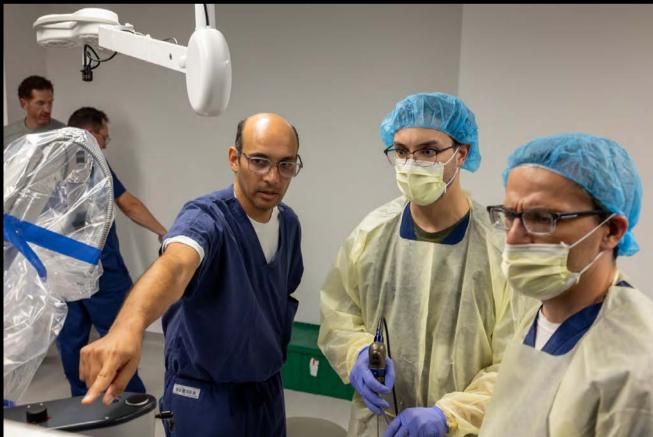

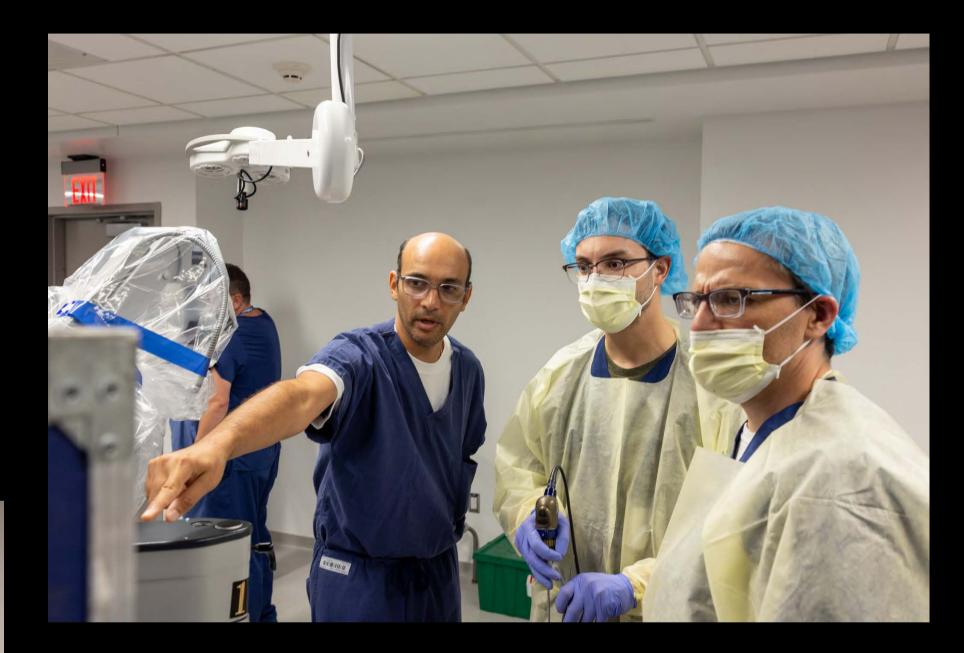

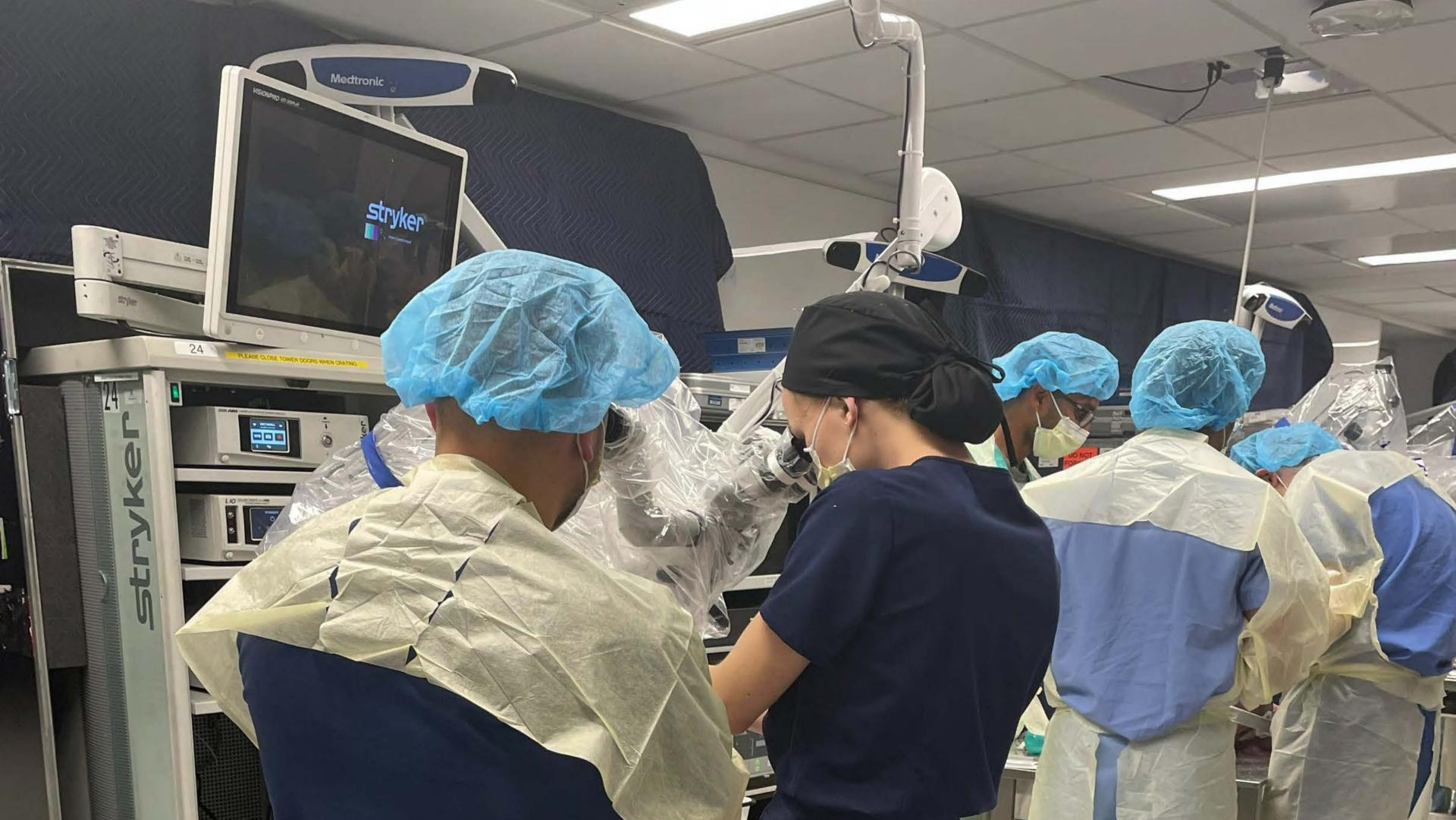

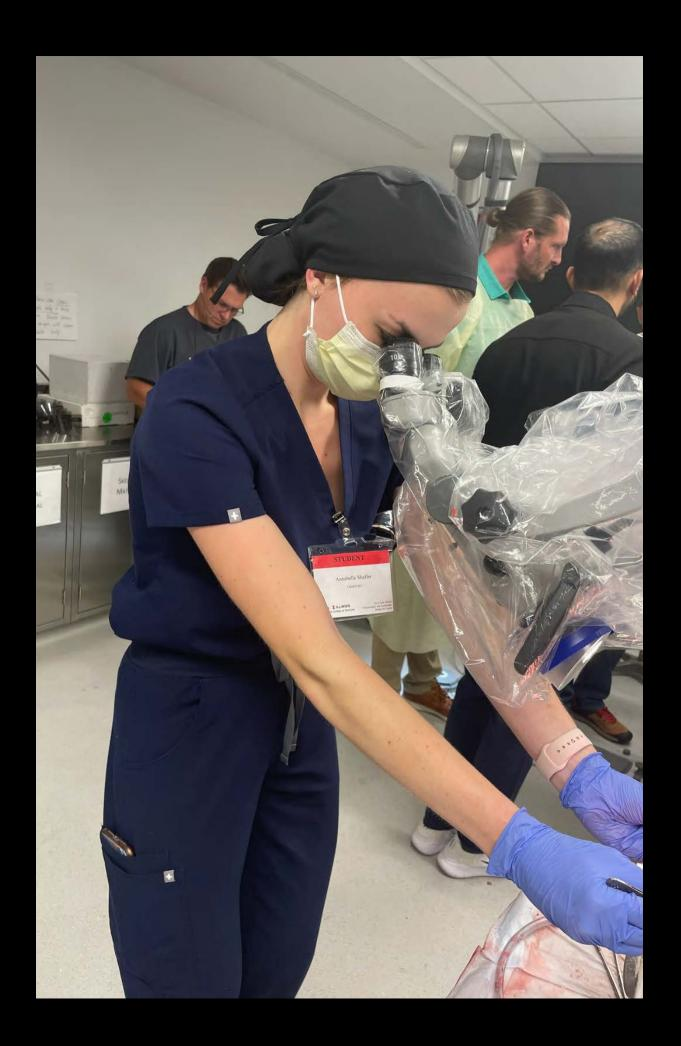

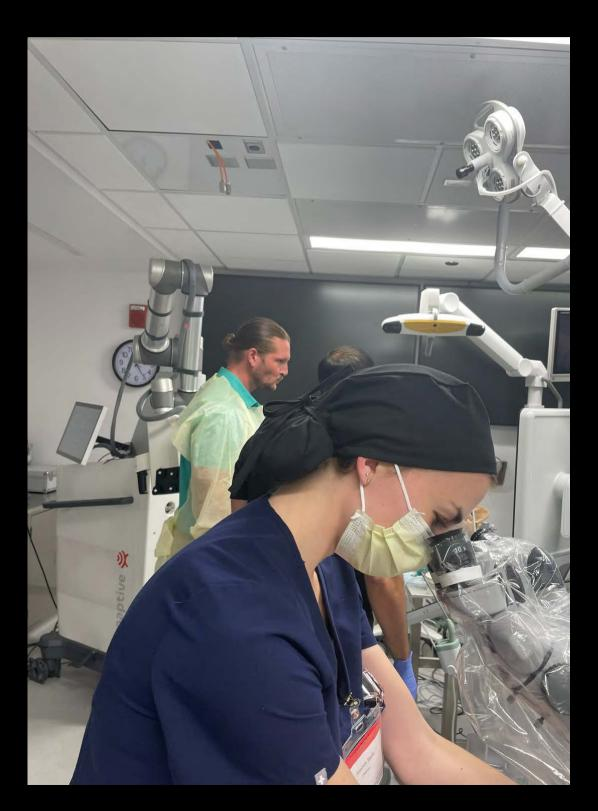



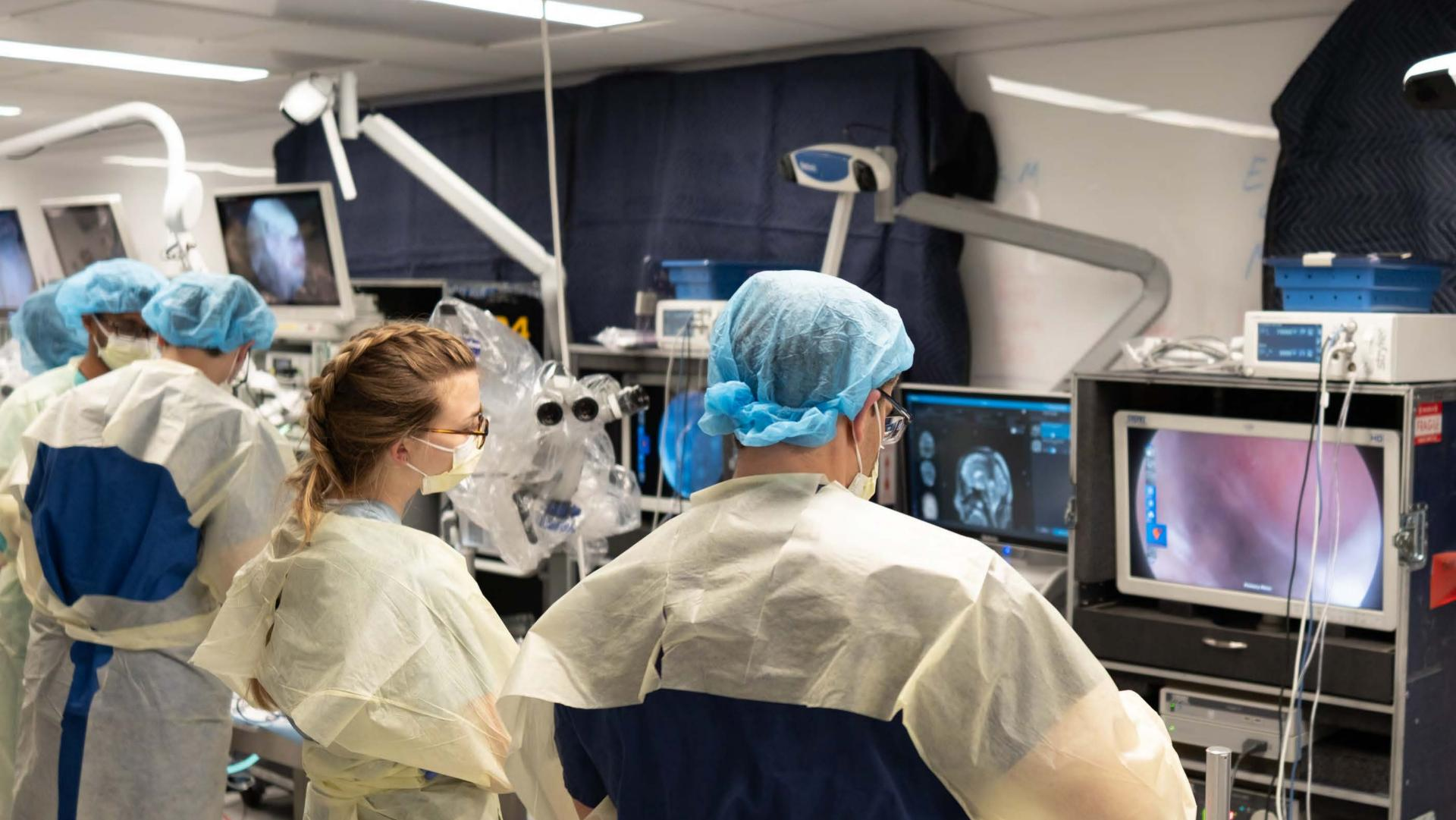



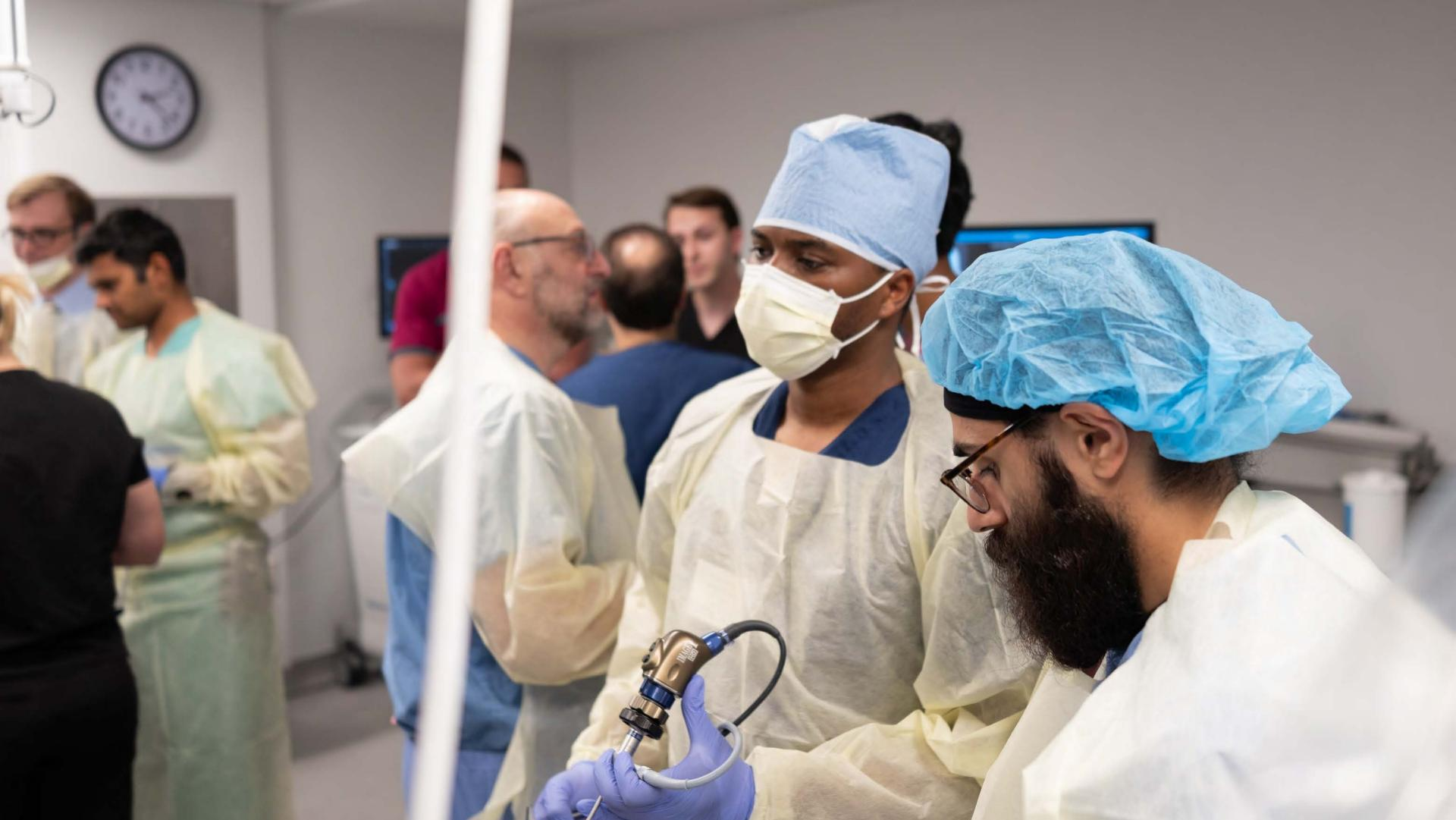

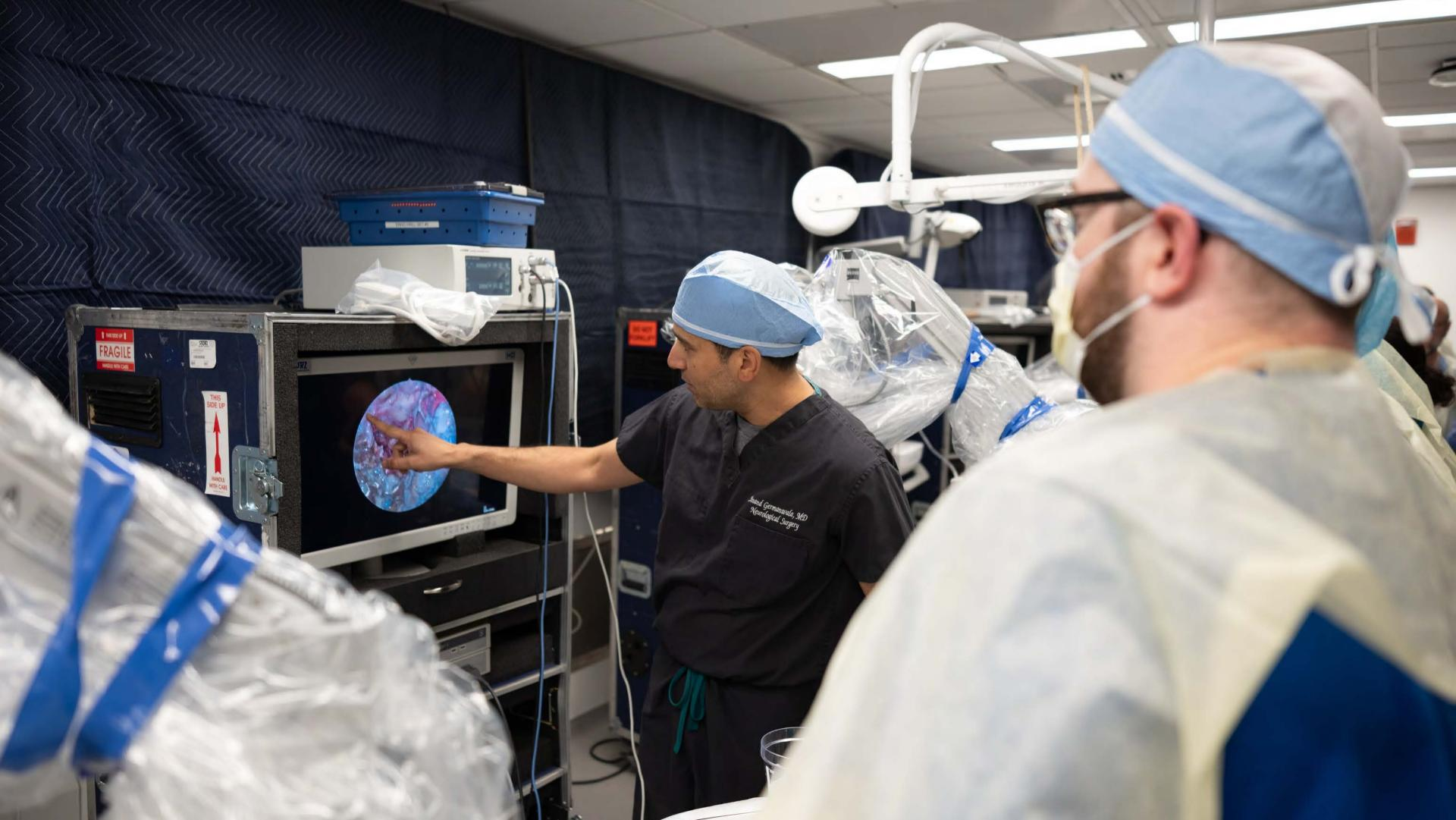



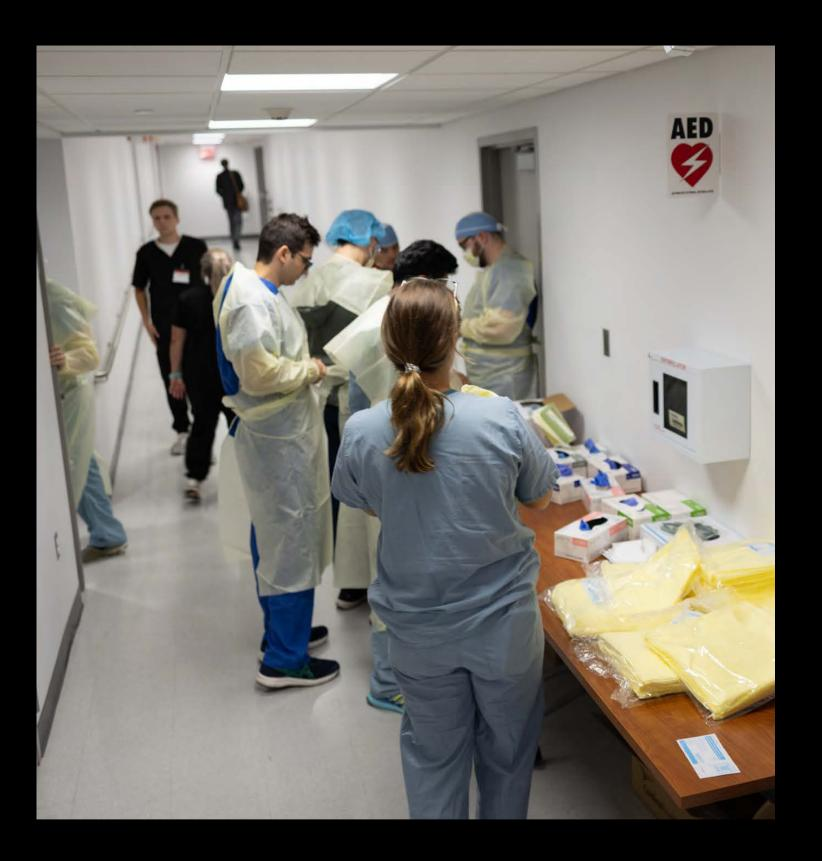

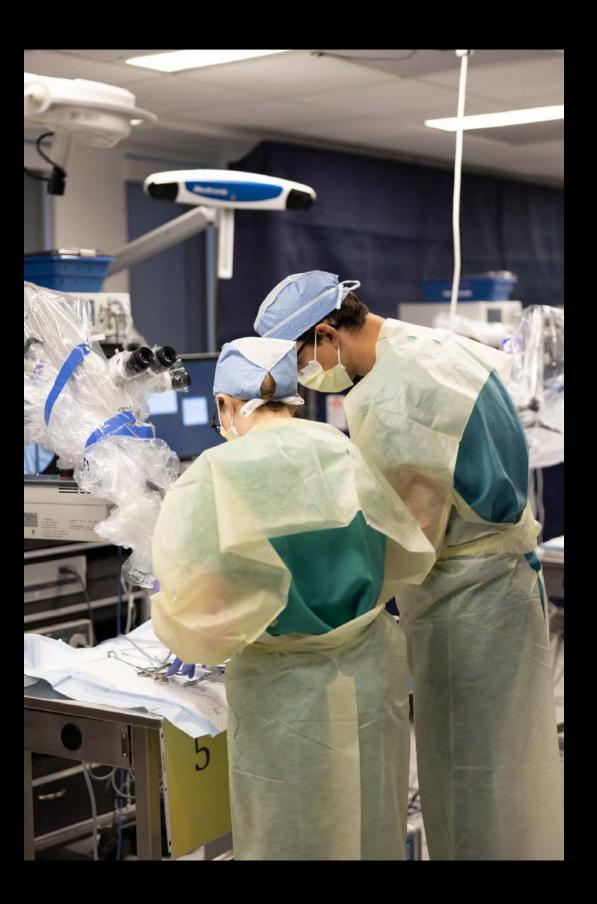

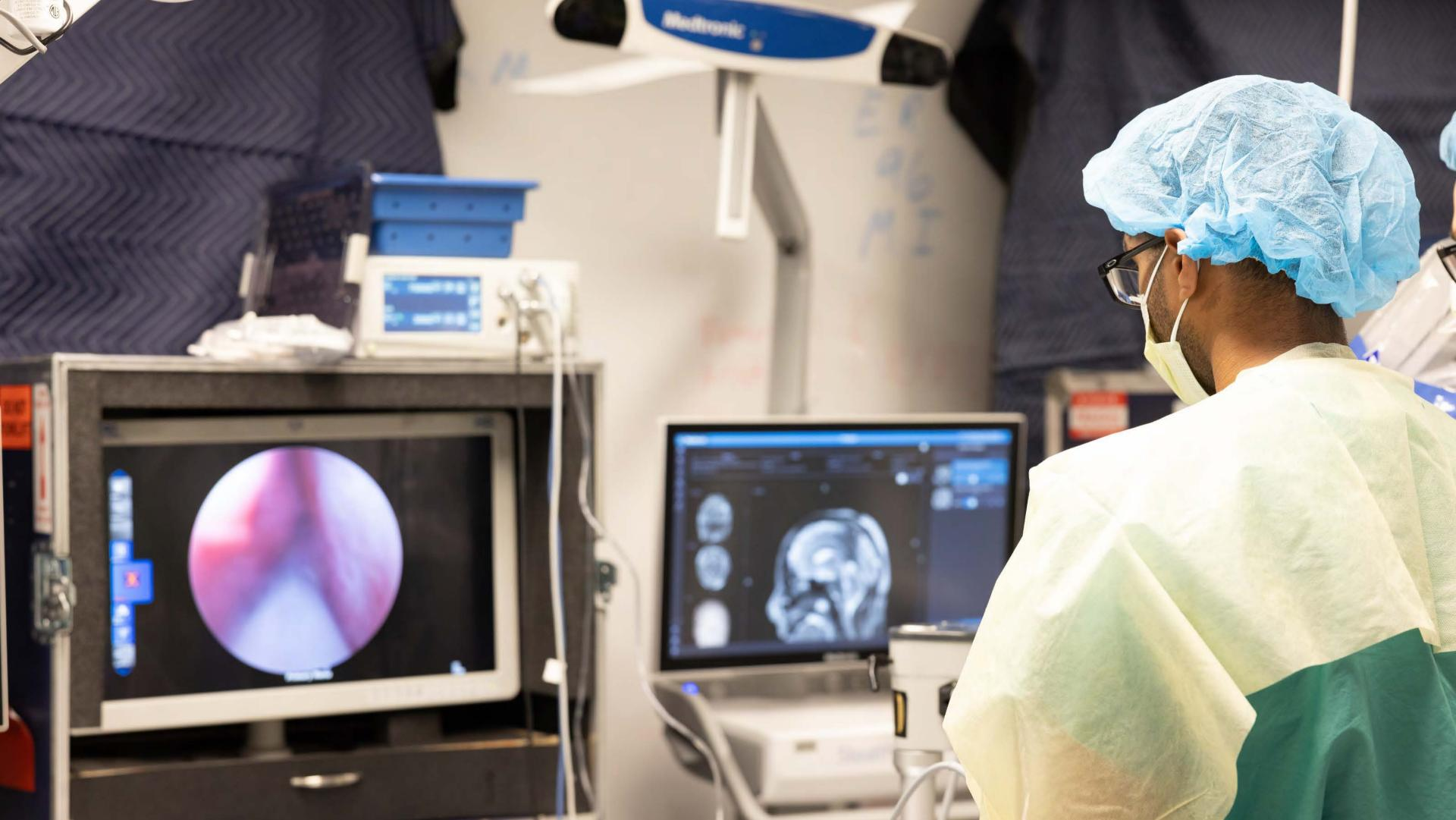

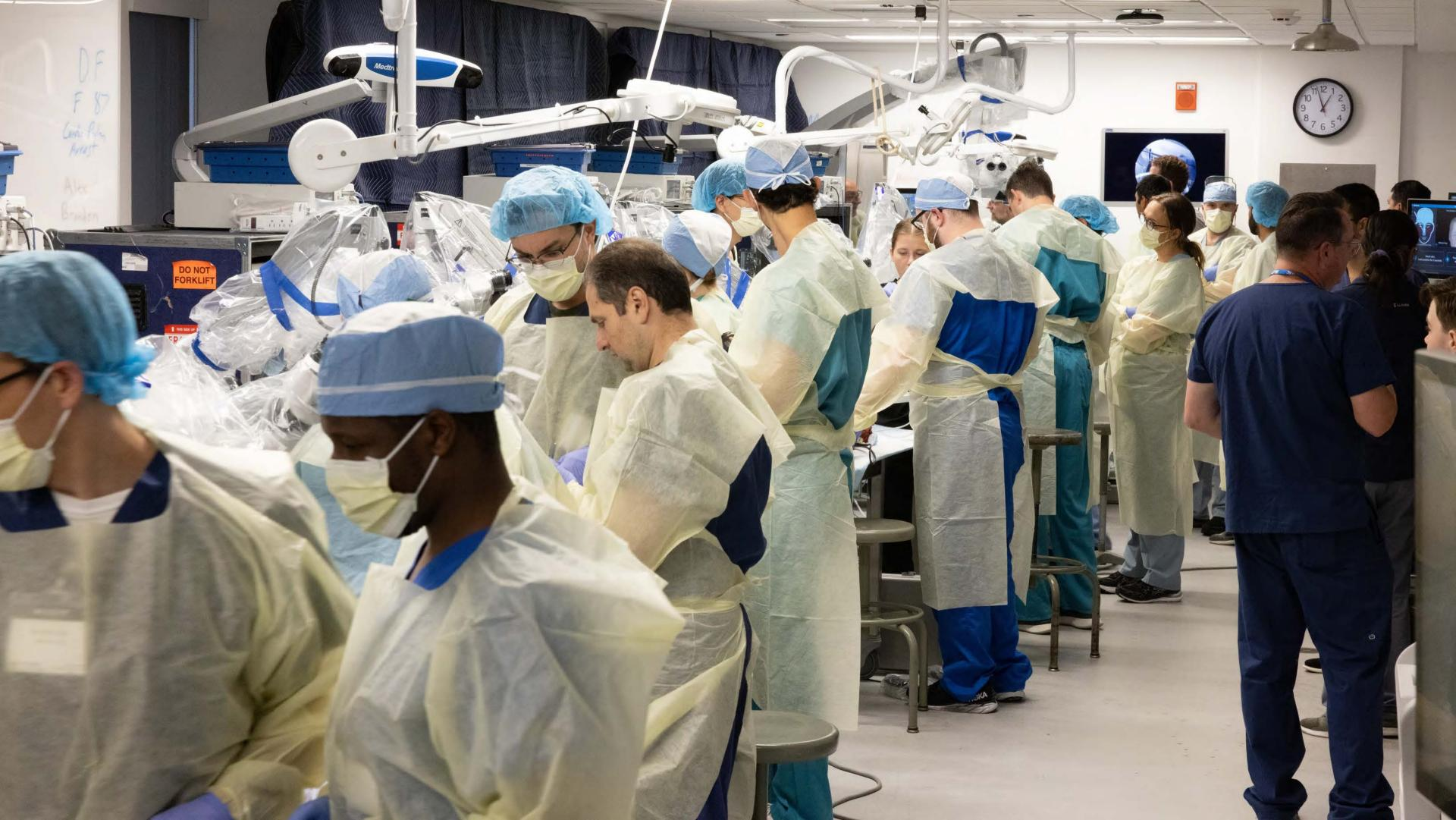

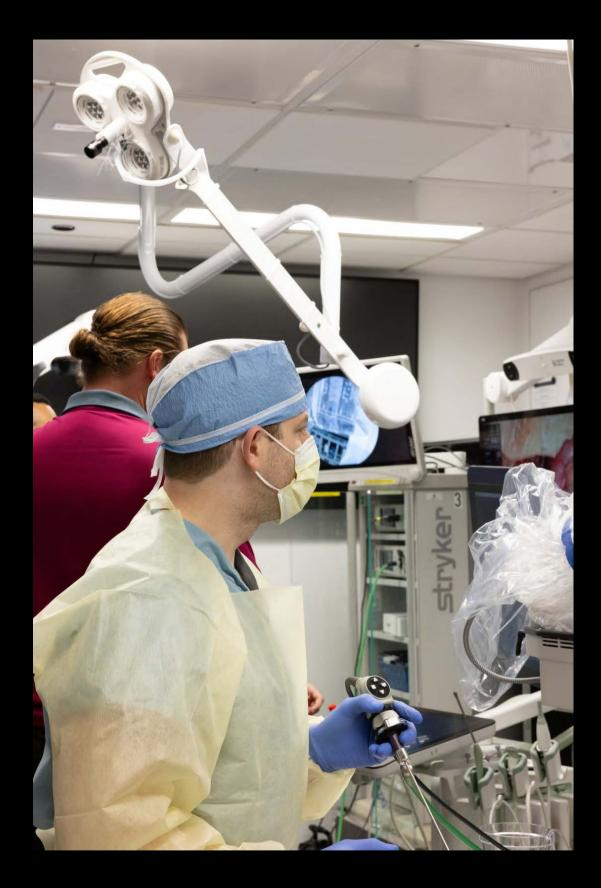

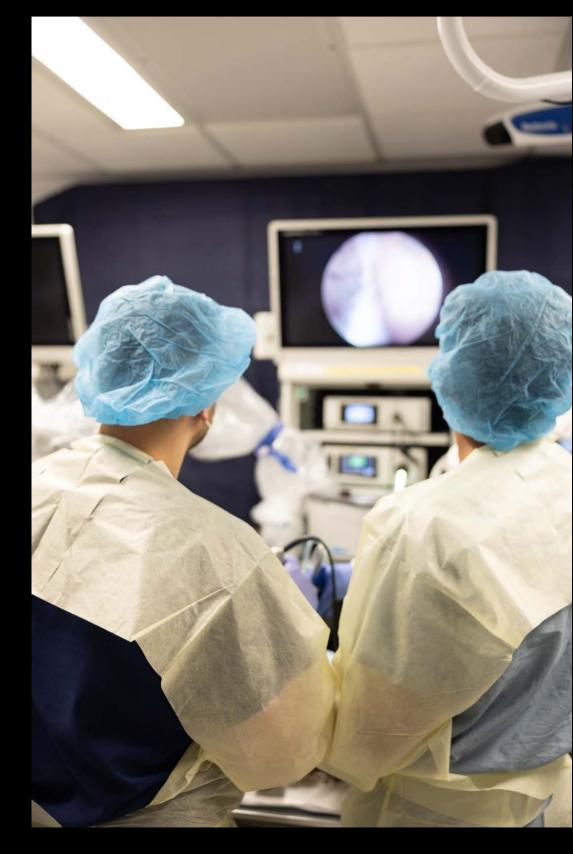

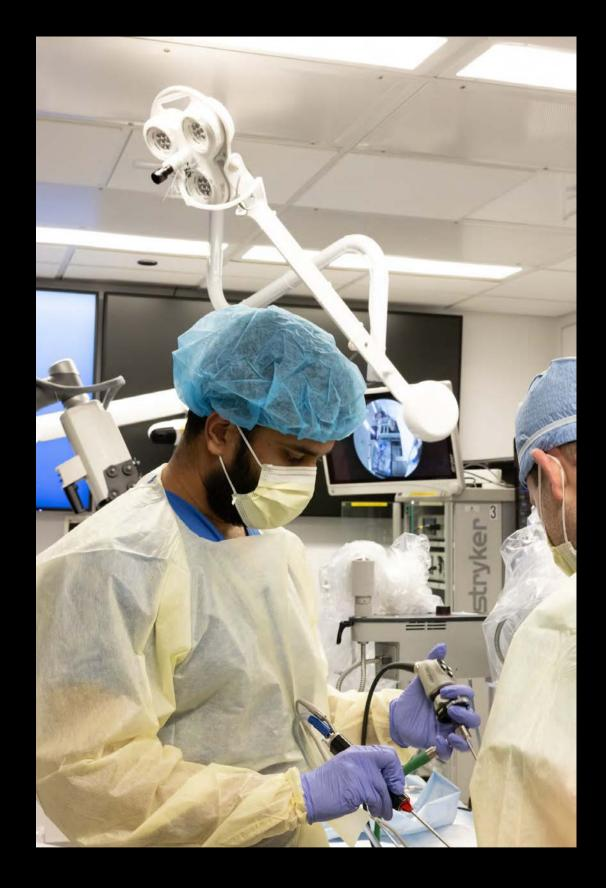

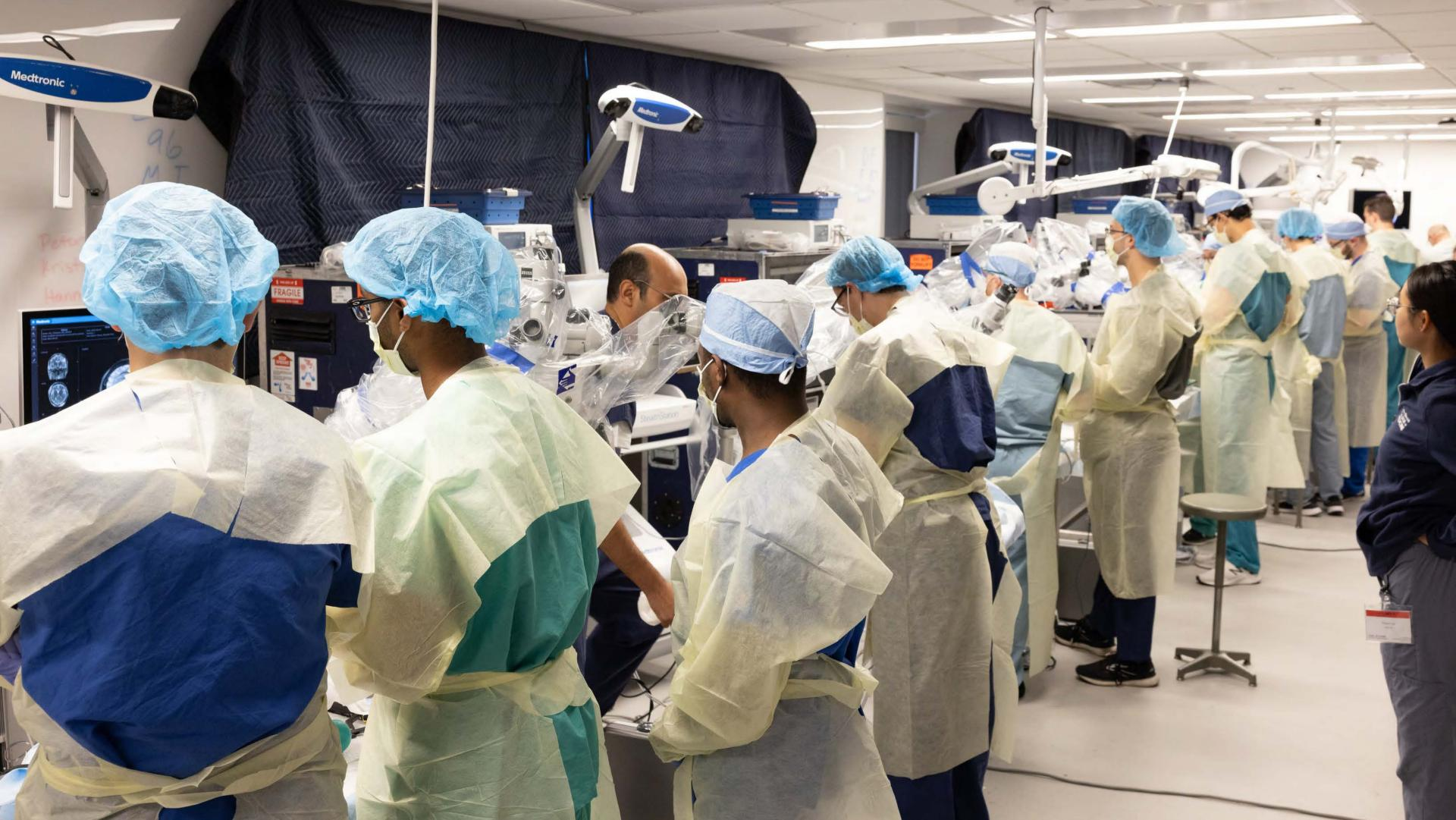

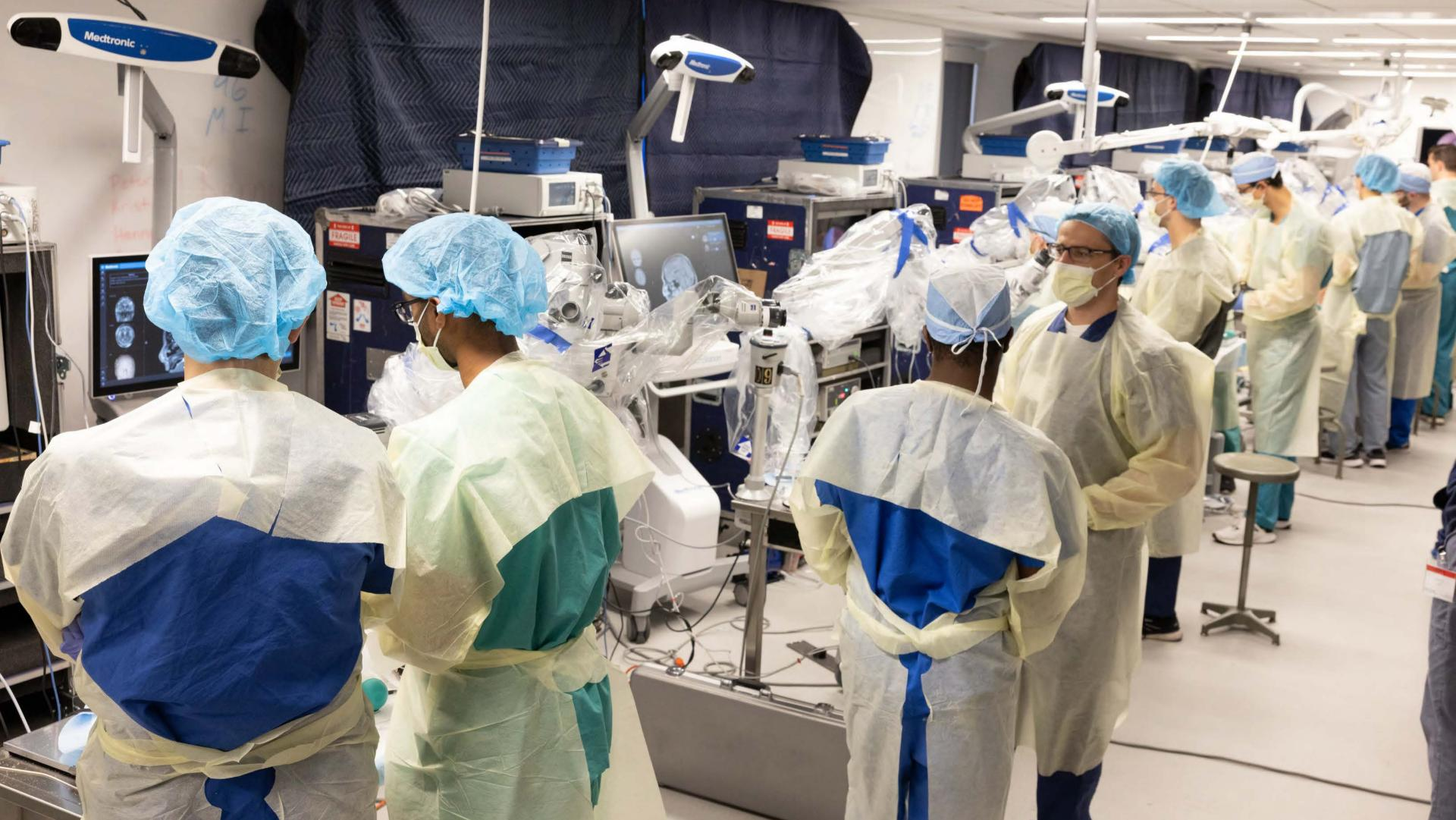

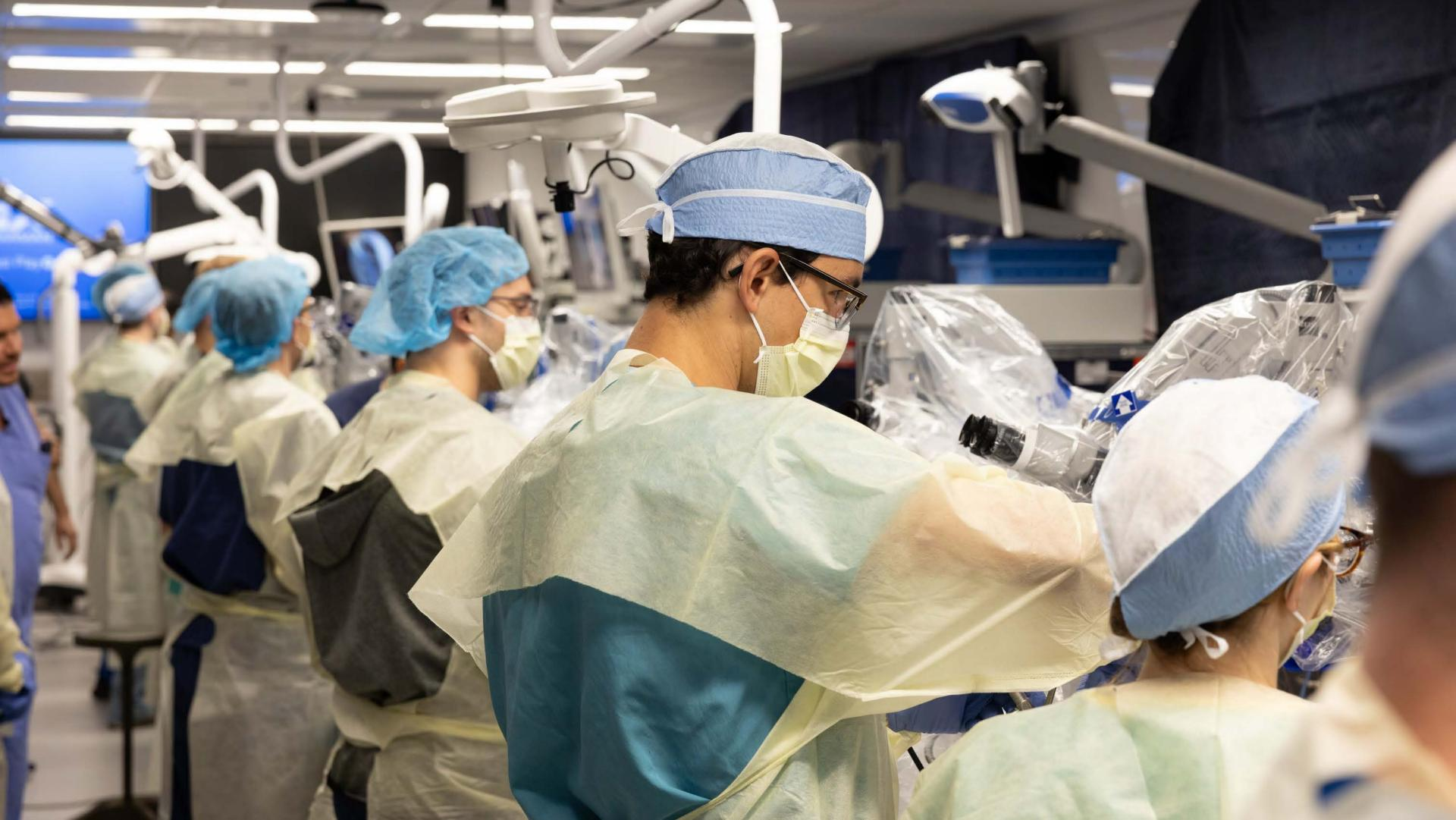

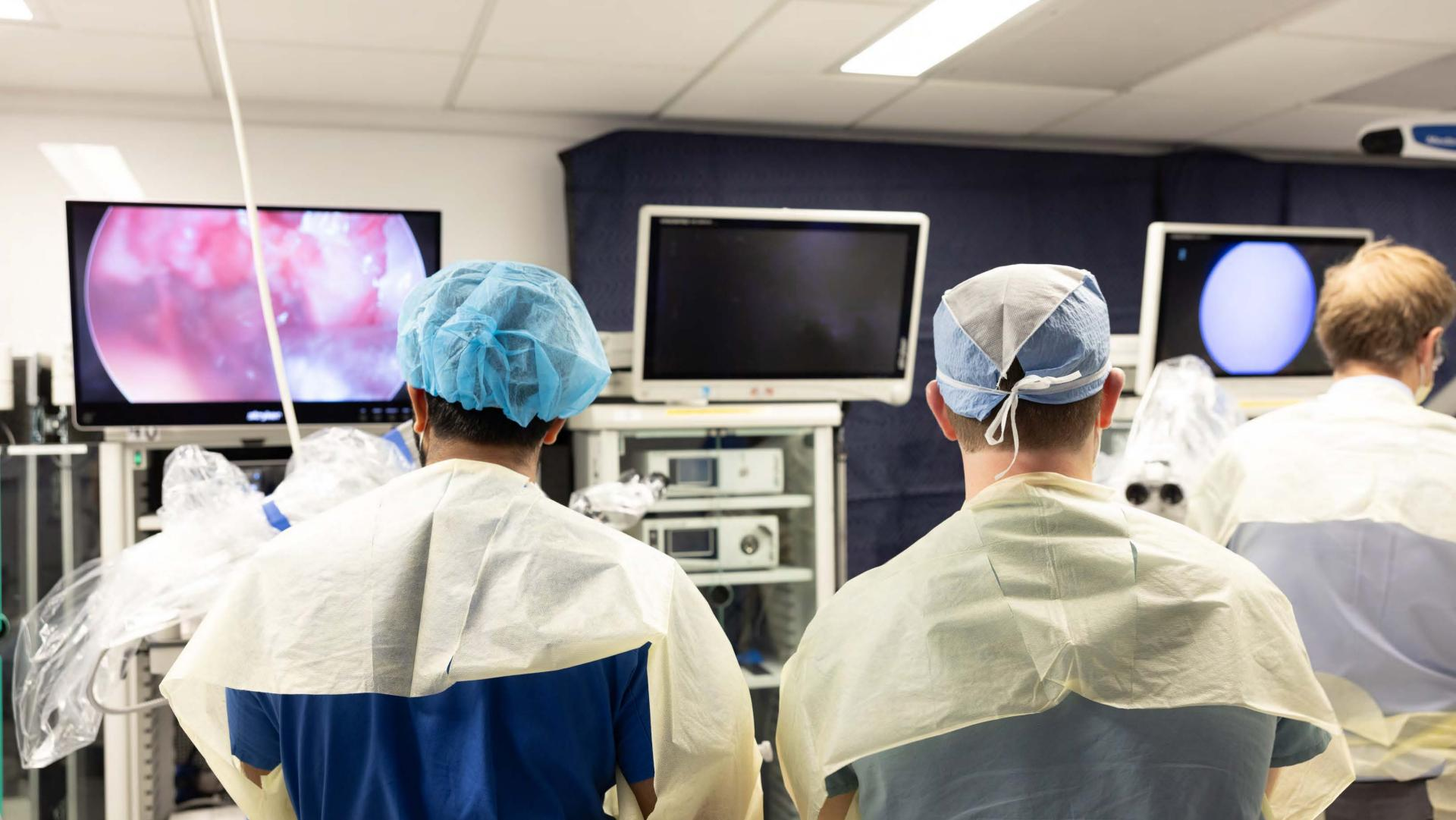

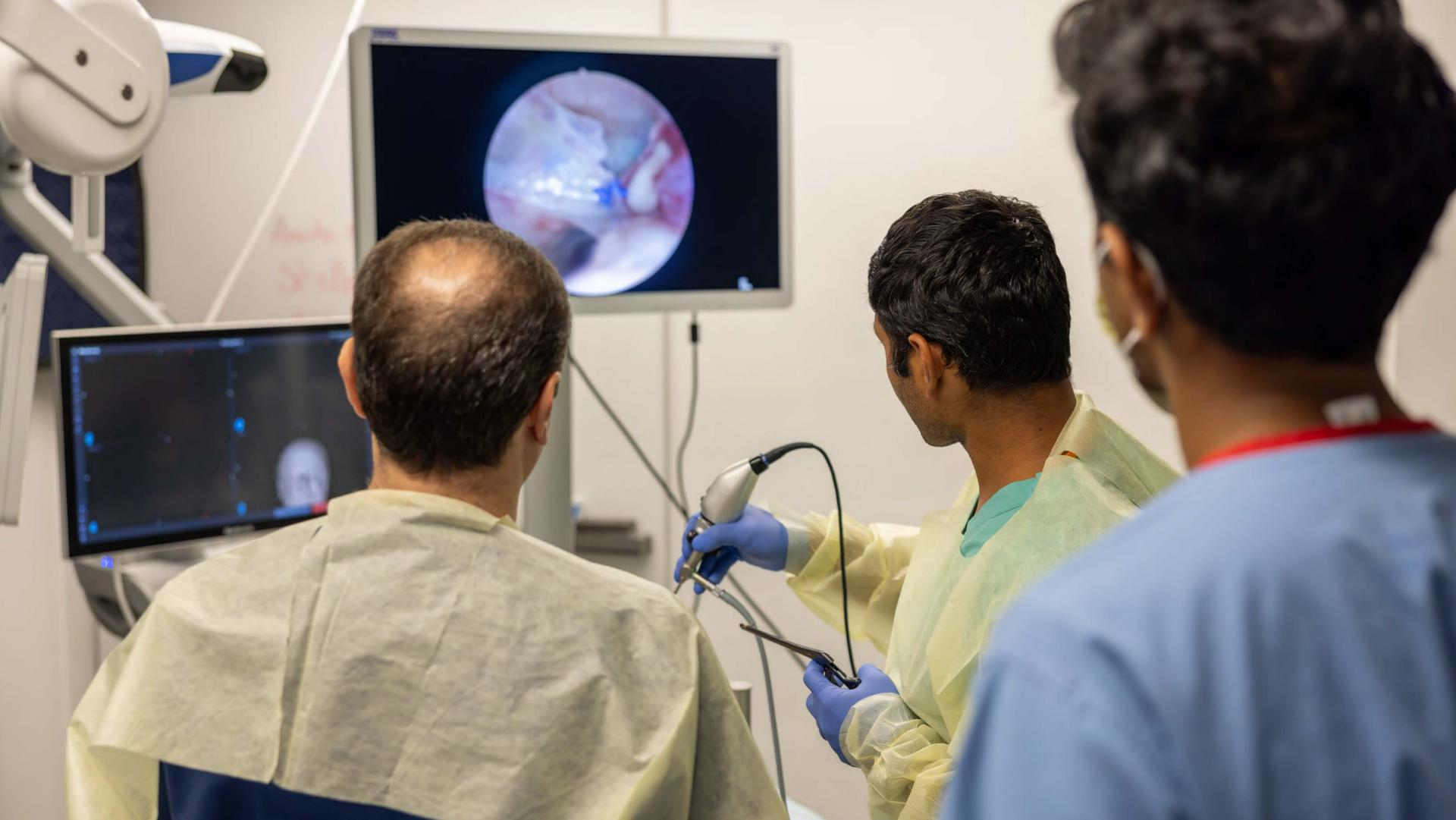

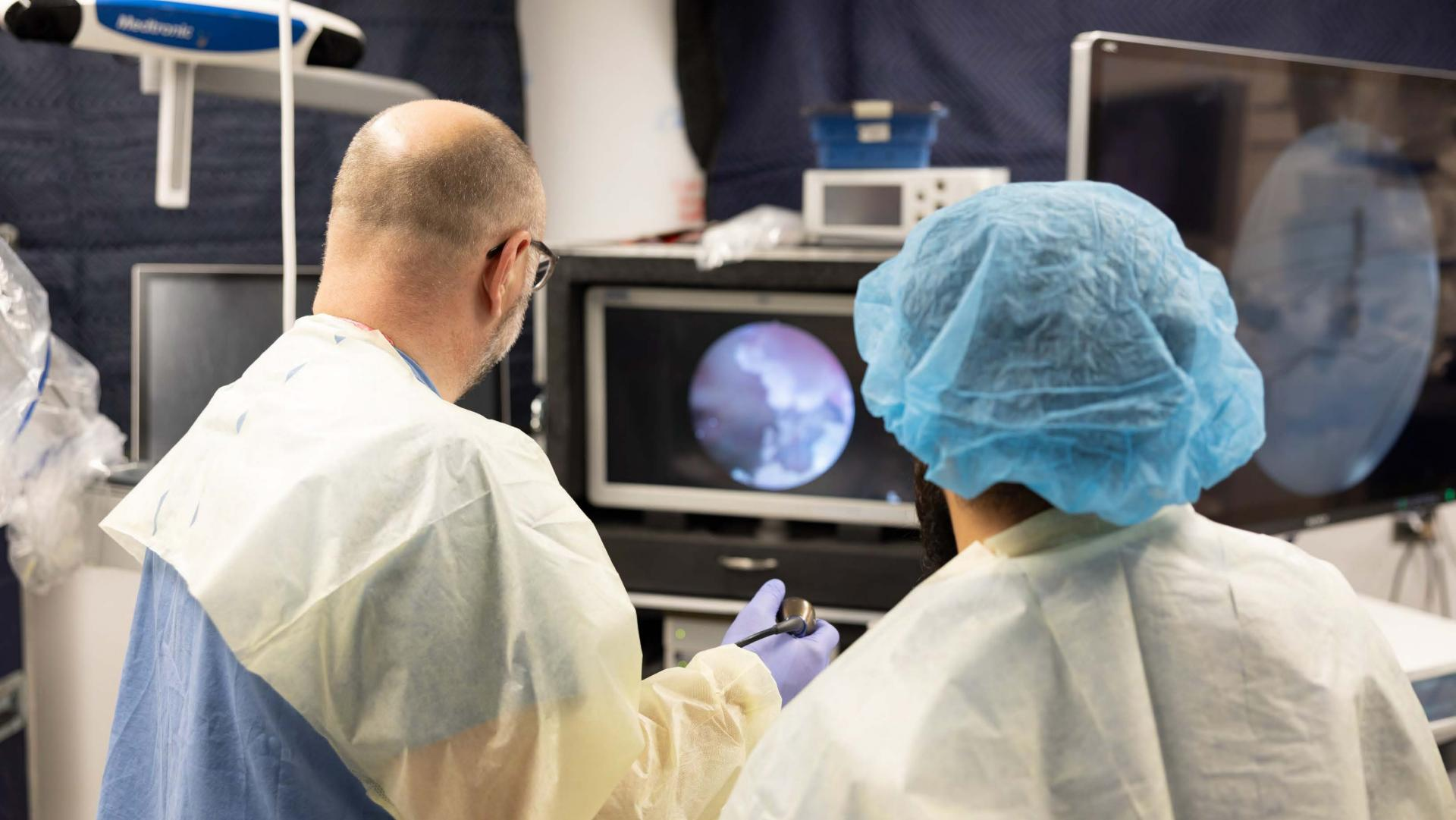

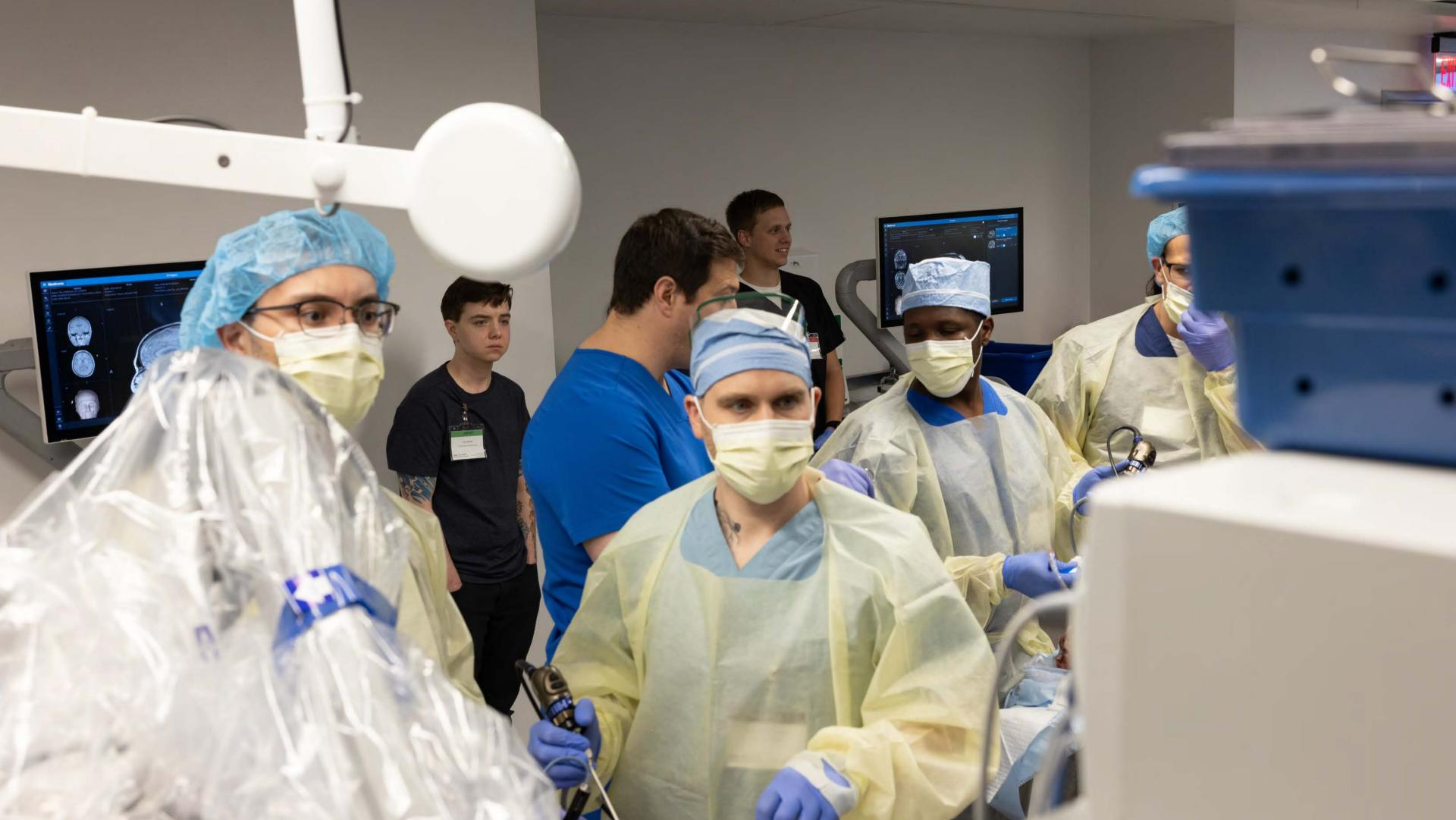

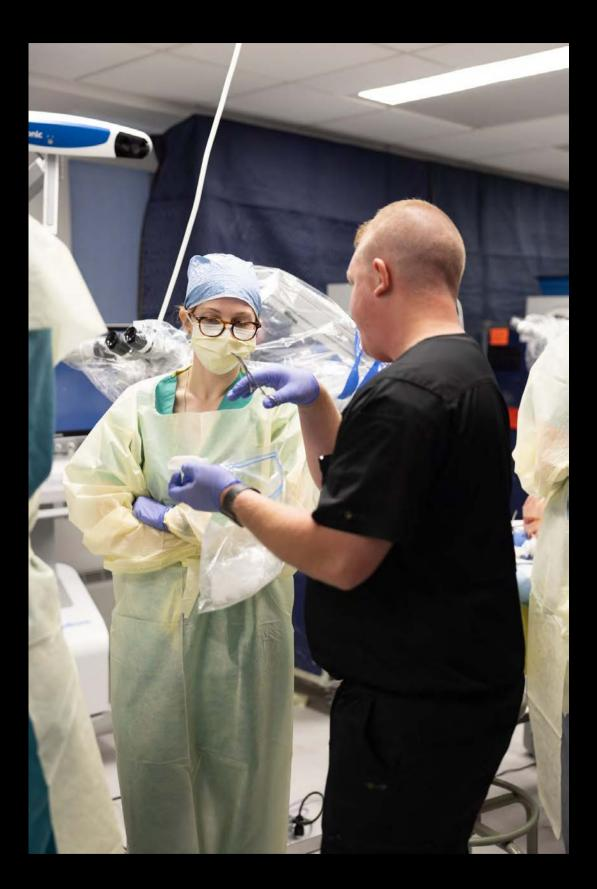

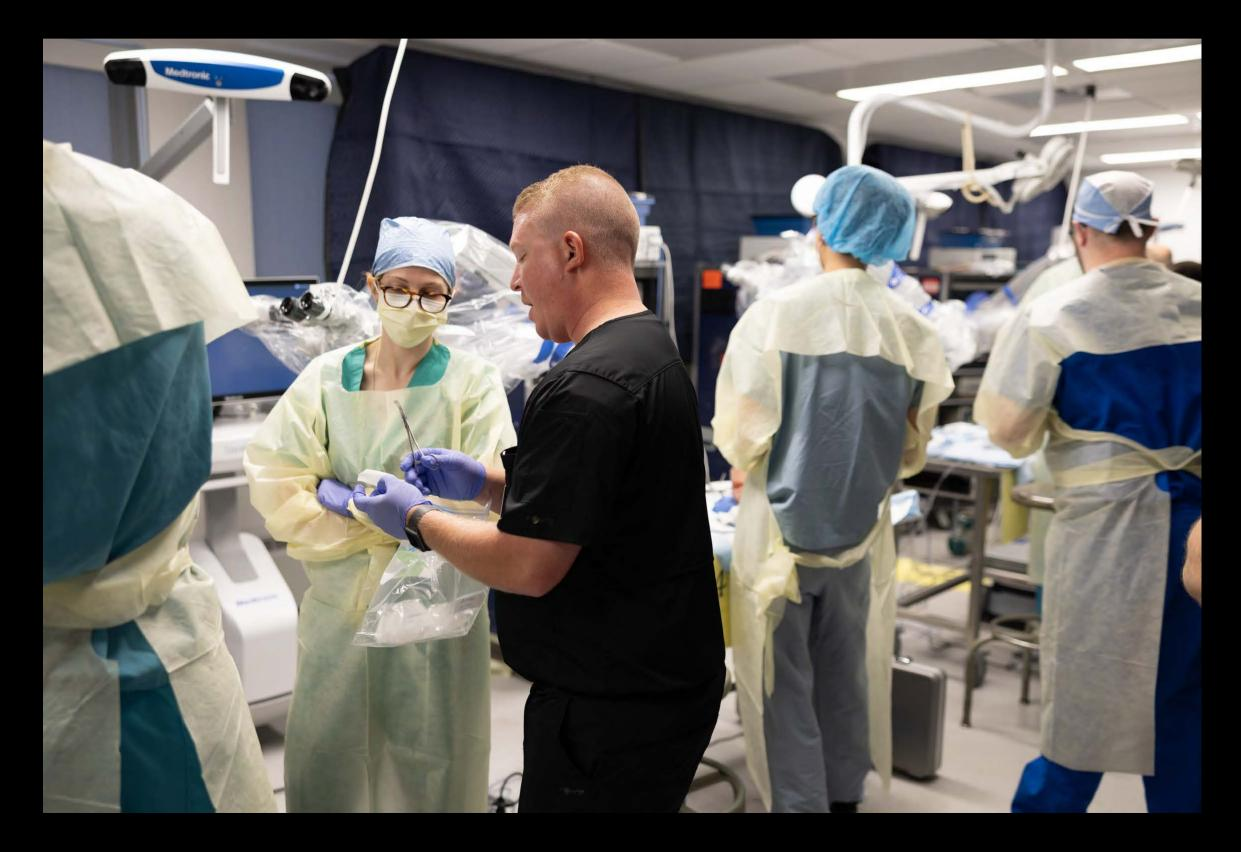

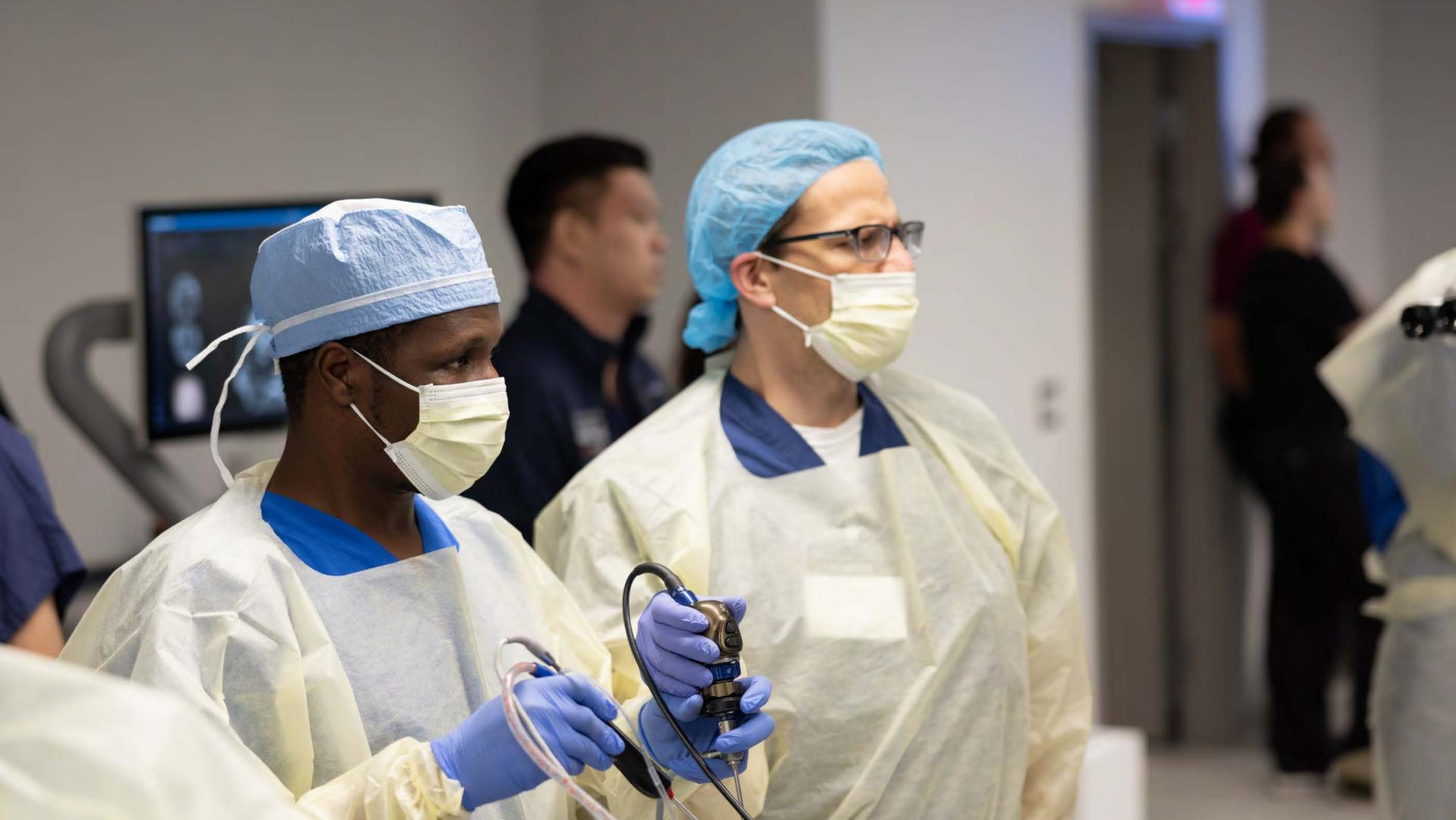

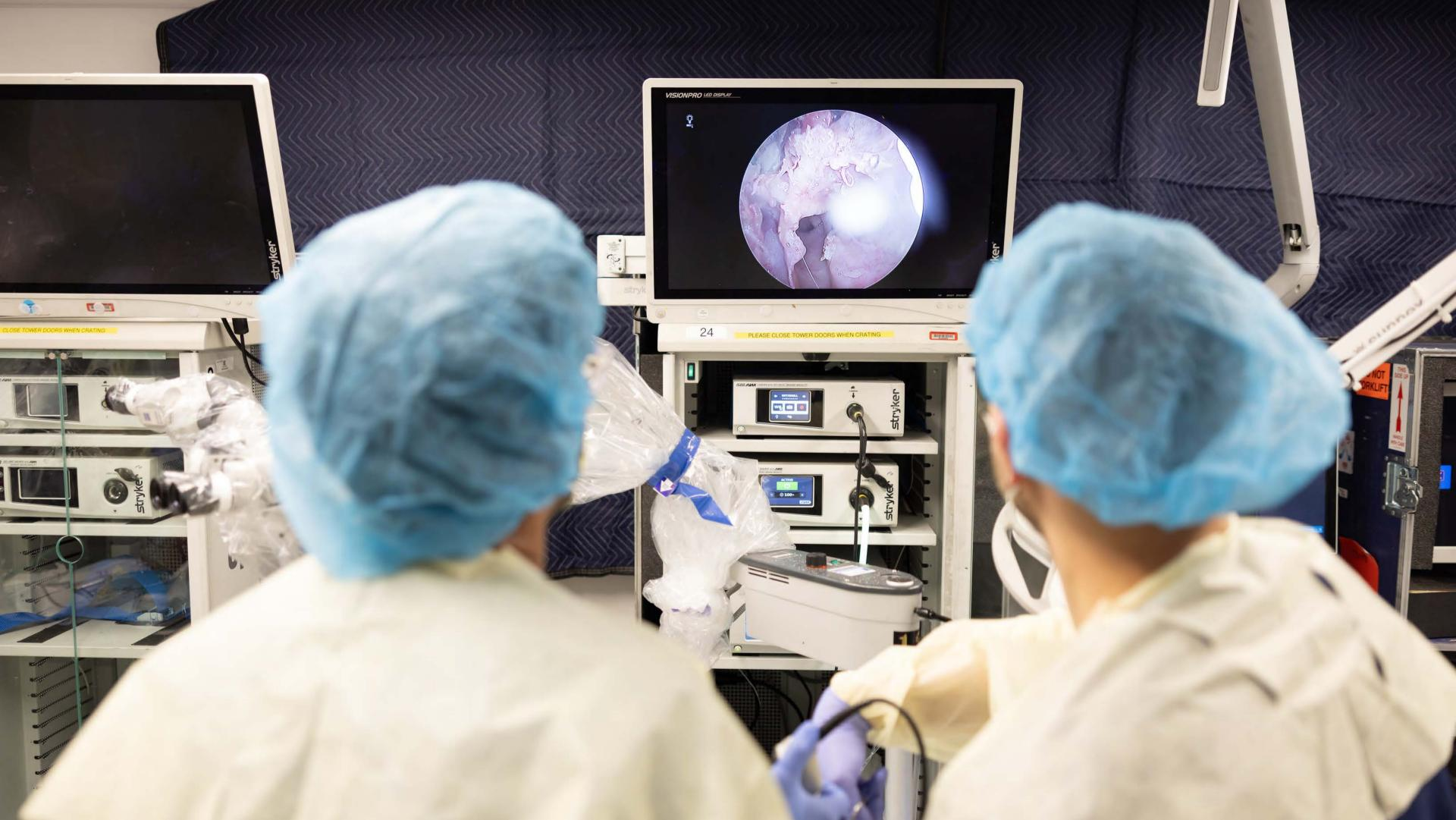



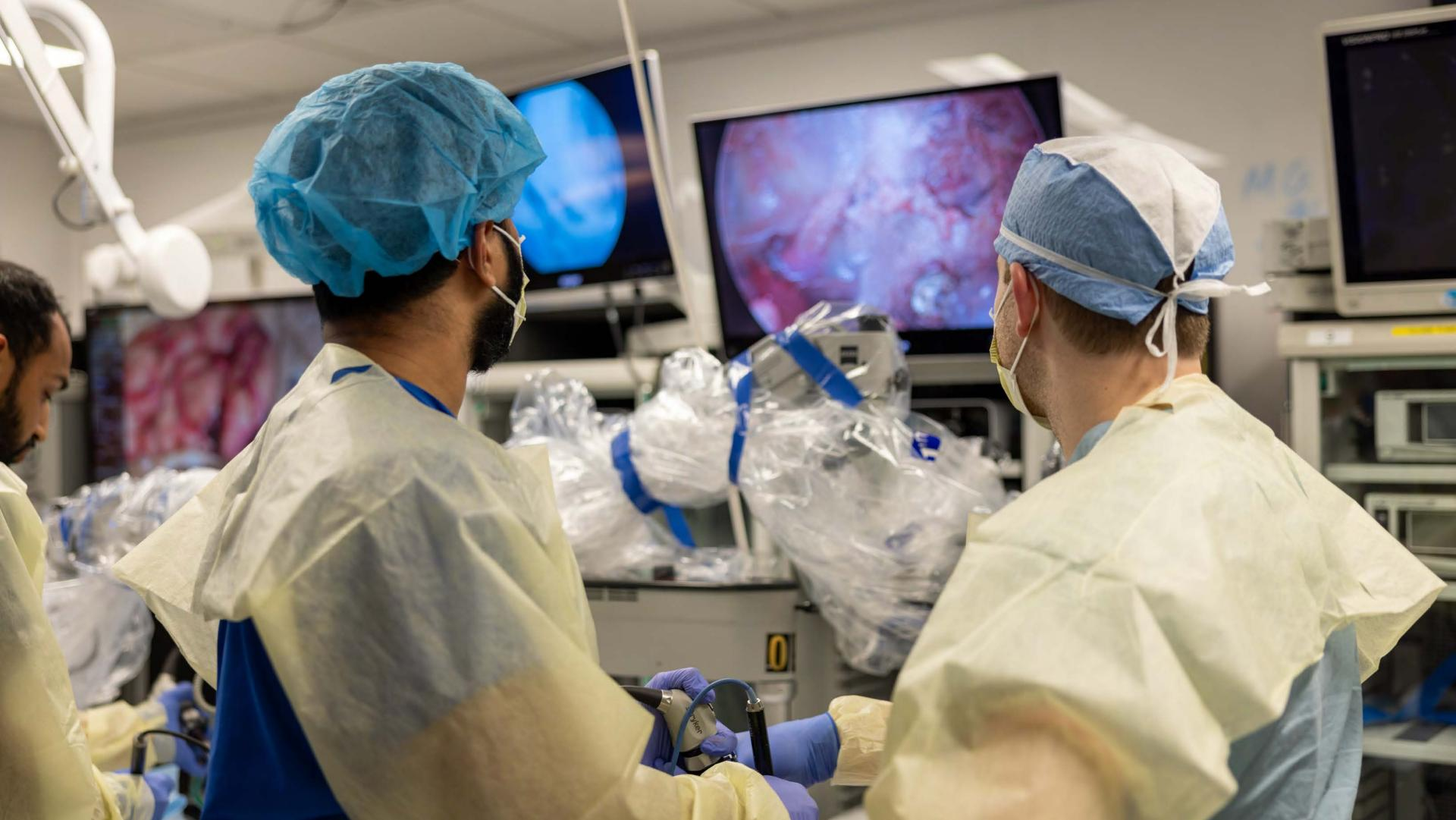



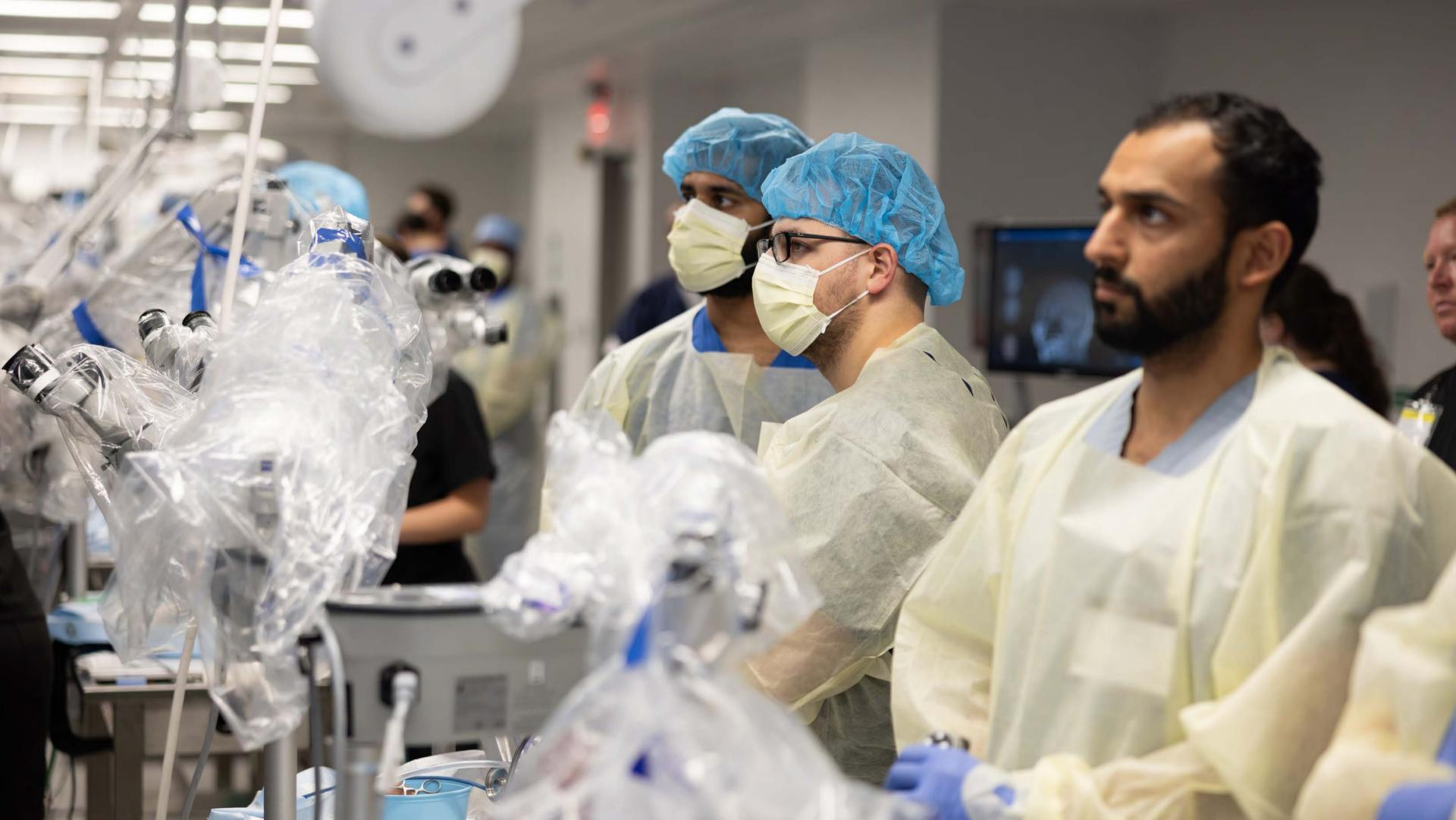

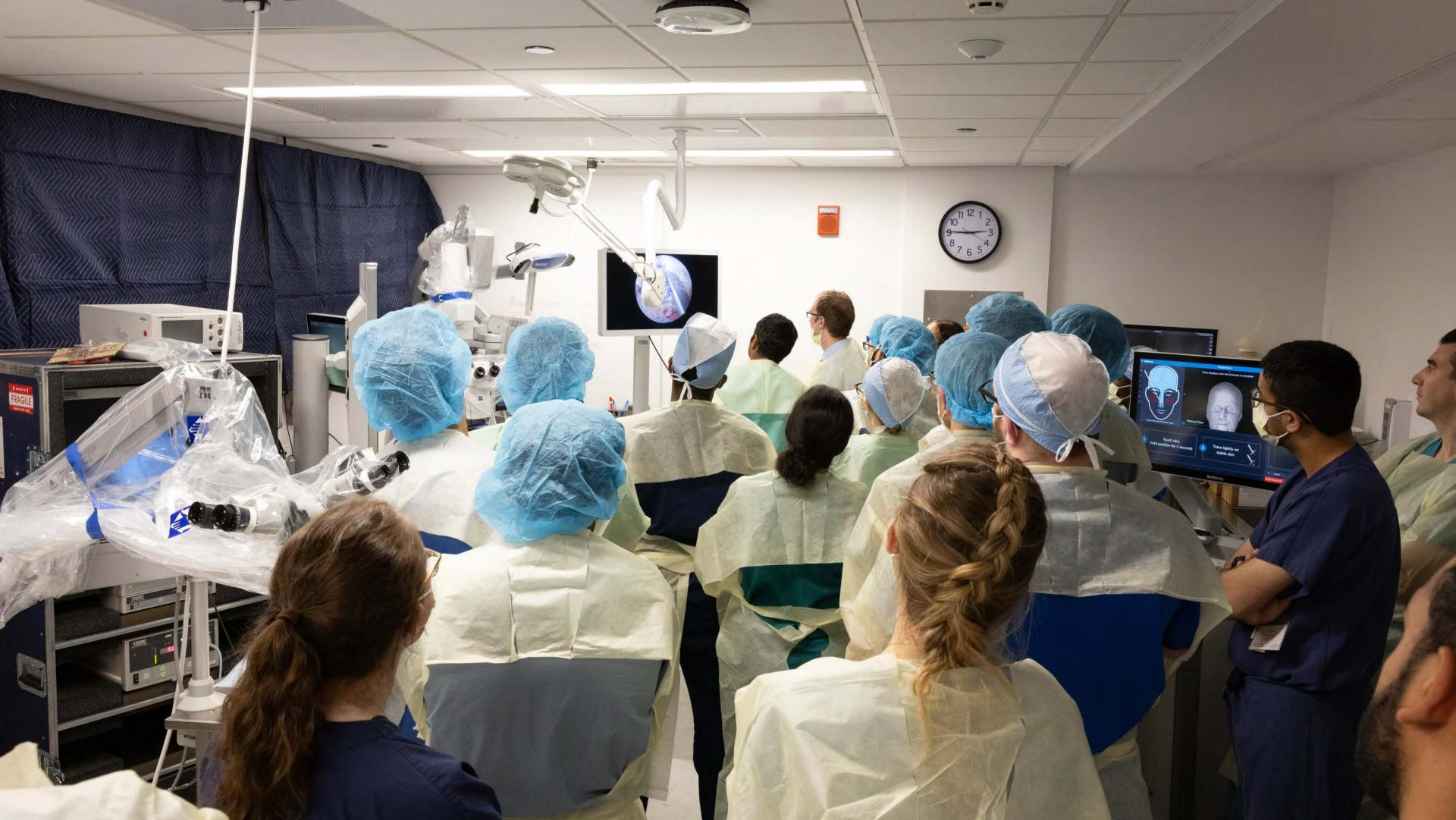

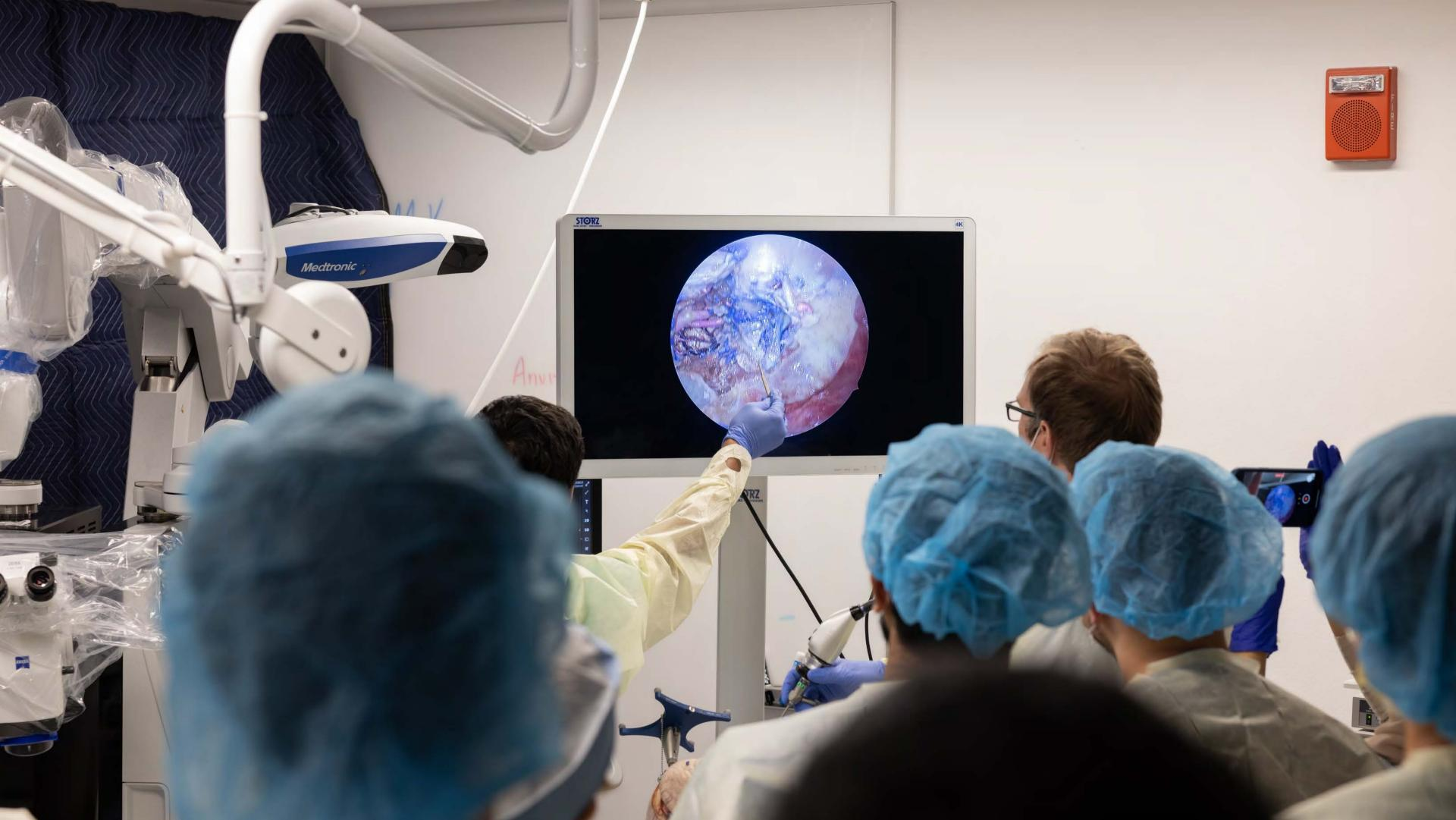



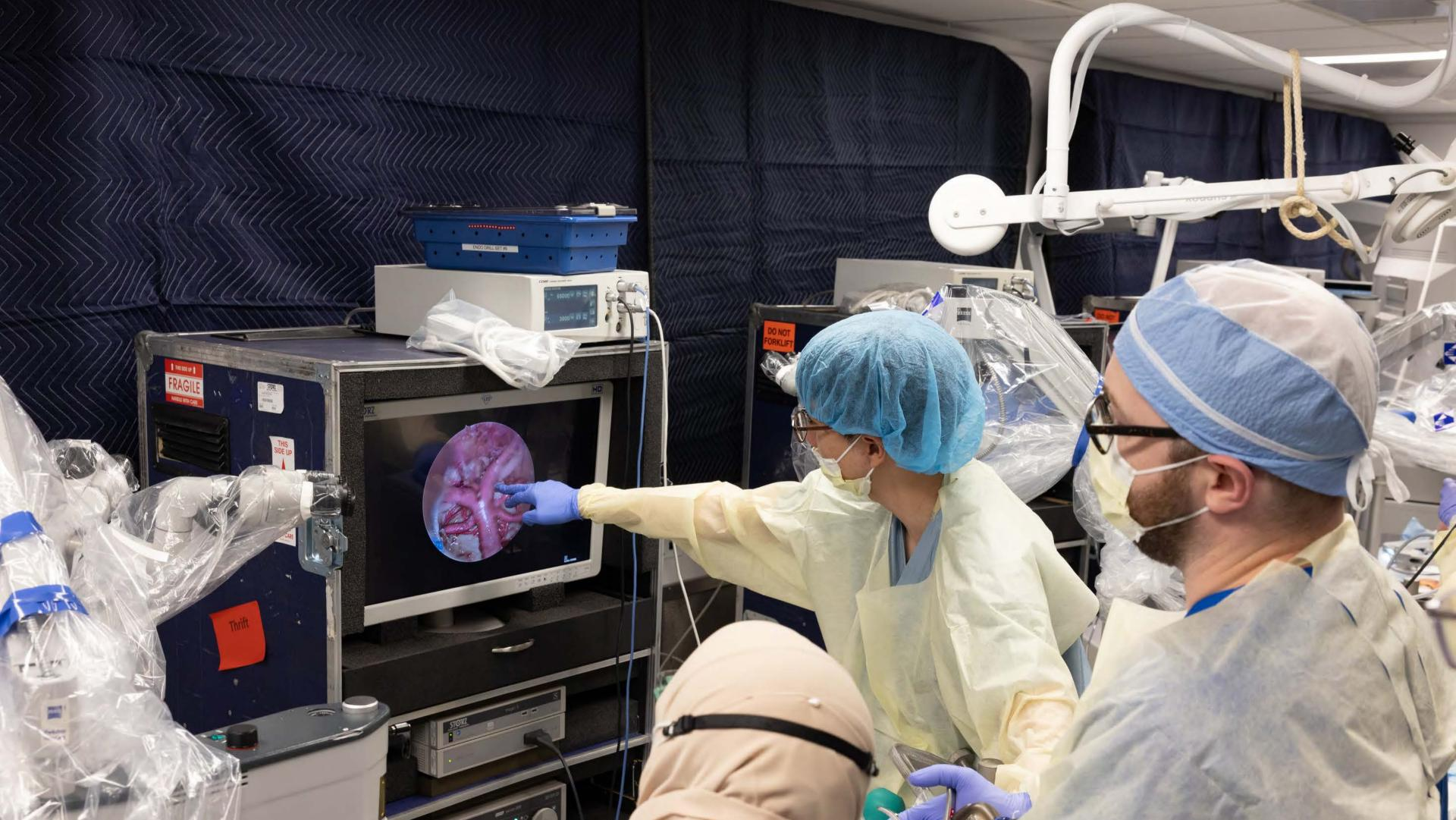

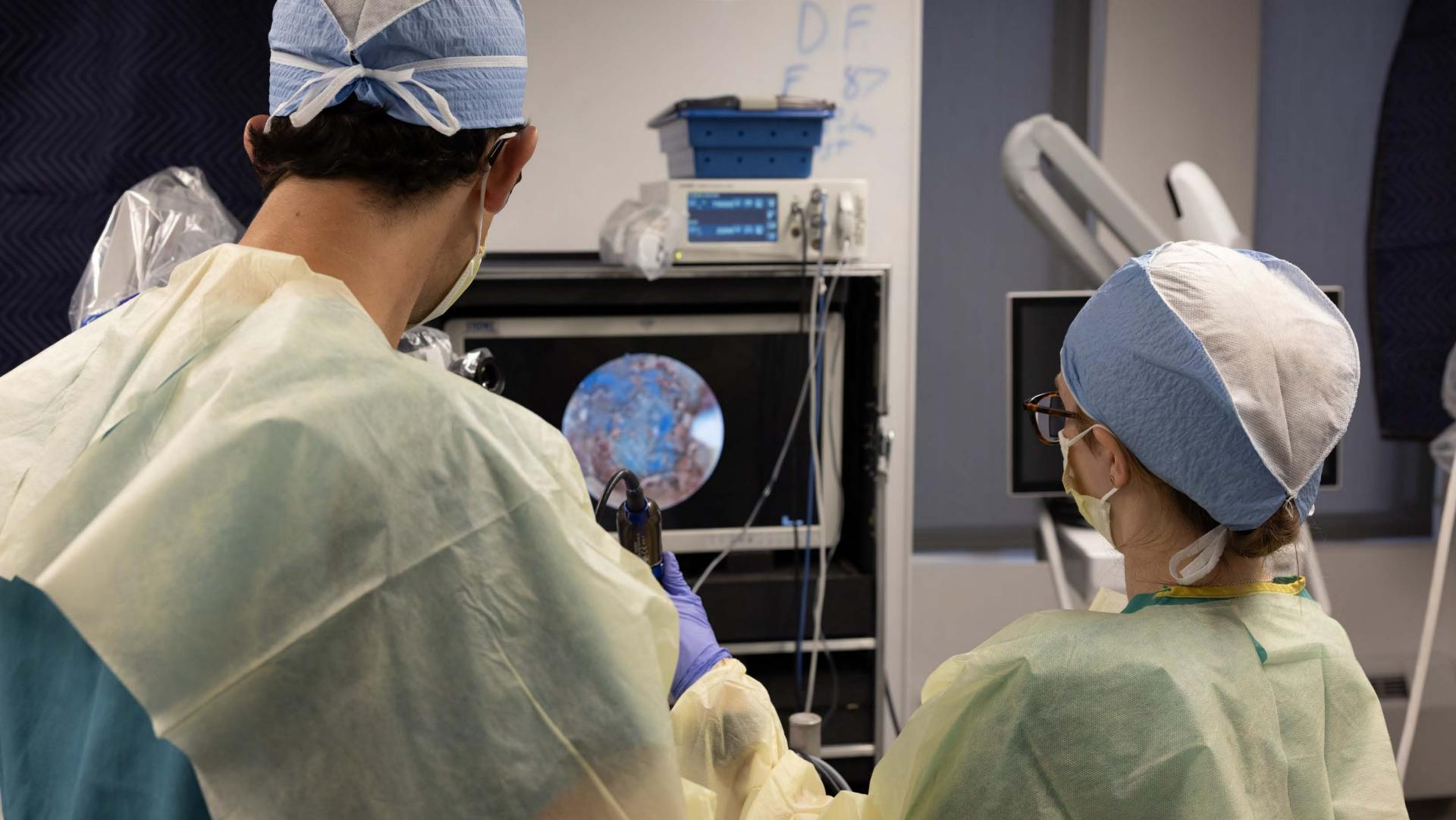

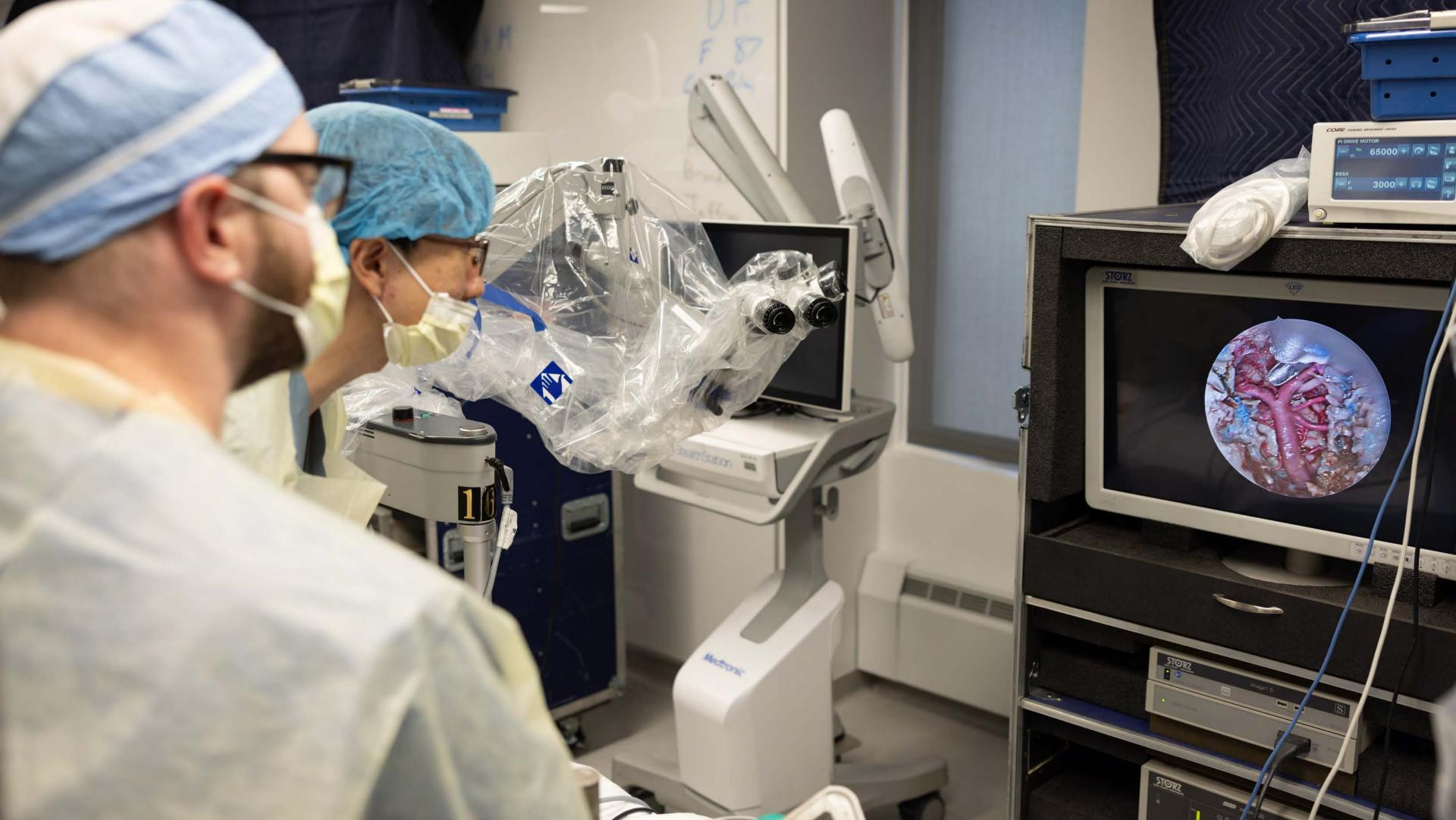

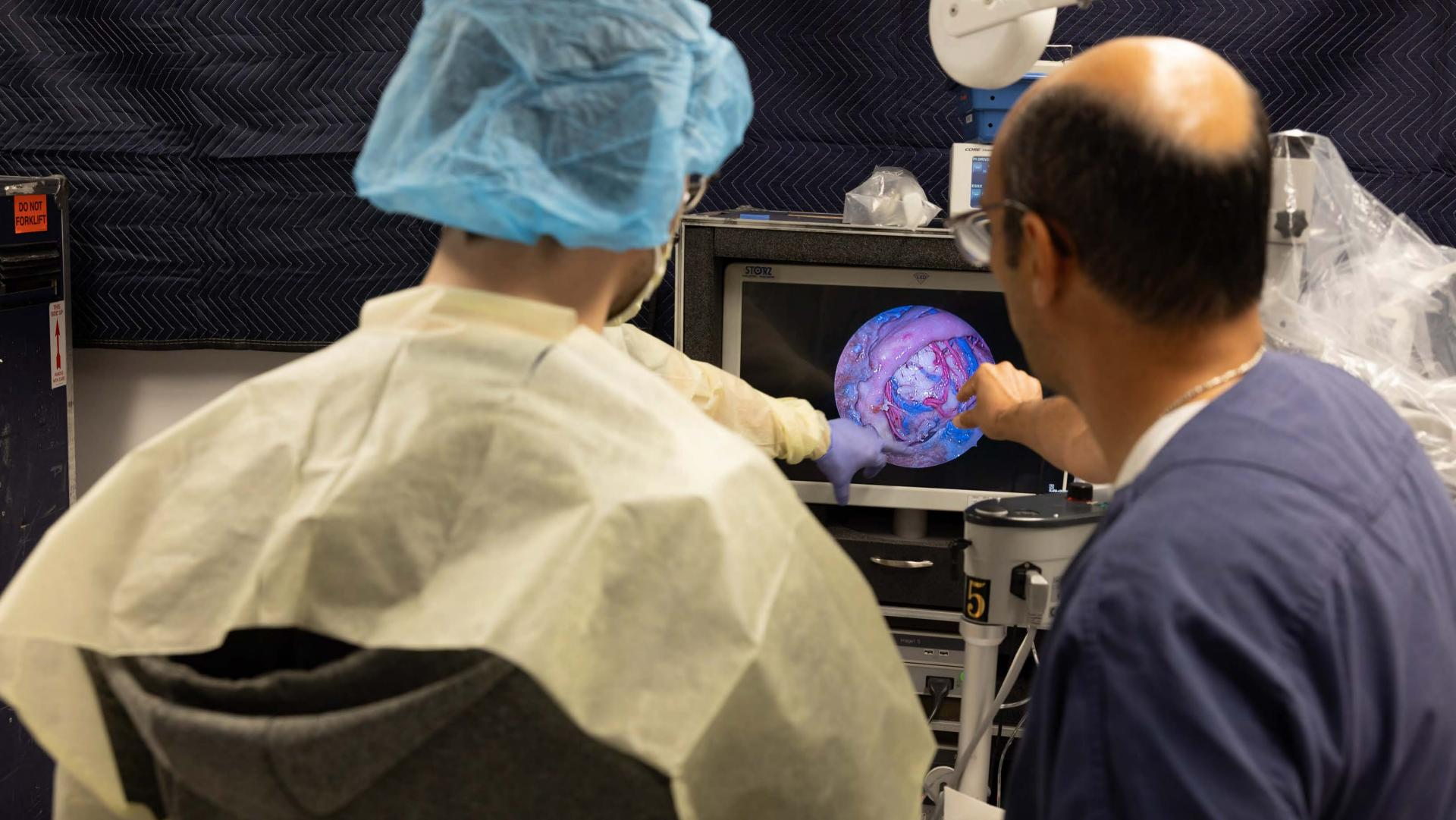

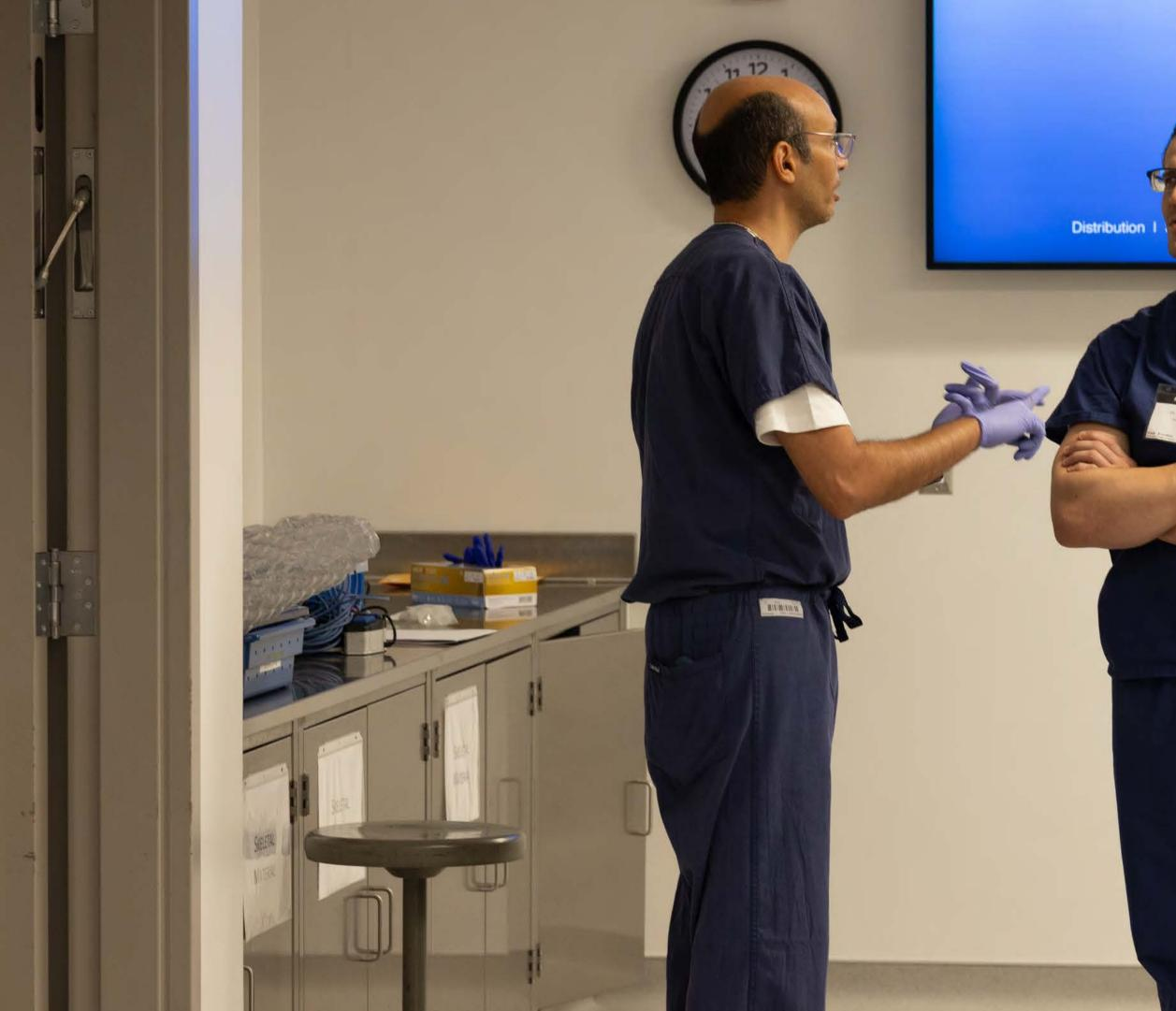



Mories Host Play

rol | Windowing | Wall Processing | Recording



